Digital Neuroanatomy

George R. Leichnetz

Department of Anatomy and Neurobiology School of Medicine, Virginia Commonwealth University



A John Wiley & Sons, Inc., Publication

Digital Neuroanatomy

Digital Neuroanatomy

George R. Leichnetz

Department of Anatomy and Neurobiology School of Medicine, Virginia Commonwealth University



A John Wiley & Sons, Inc., Publication

Copyright © 2006 by John Wiley & Sons, Inc. All rights reserved

Published by John Wiley & Sons, Inc., Hoboken, New Jersey Published simultaneously in Canada

No part of this publication may be reproduced, stored in a retrieval system, or transmitted in any form or by any means, electronic, mechanical, photocopying, recording, scanning, or otherwise, except as permitted under Section 107 or 108 of the 1976 United States Copyright Act, without either the prior written permission of the Publisher, or authorization through payment of the appropriate per-copy fee to the Copyright Clearance Center, Inc., 222 Rosewood Drive, Danvers, MA 01923, (978) 750-8400, fax (978) 750-4470, or on the web at www.copyright.com. Requests to the Publisher for permission should be addressed to the Permissions Department, John Wiley & Sons, Inc., 111 River Street, Hoboken, NJ 07030, (201) 748-6011, fax (201) 748-6008, or online at http://www.wiley.com/go/permission.

Limit of Liability/Disclaimer of Warranty: While the publisher and author have used their best efforts in preparing this book, they make no representations or warranties with respect to the accuracy or completeness of the contents of this book and specifically disclaim any implied warranties of merchantability or fitness for a particular purpose. No warranty may be created or extended by sales representatives or written sales materials. The advice and strategies contained herein may not be suitable for your situation. You should consult with a professional where appropriate. Neither the publisher nor author shall be liable for any loss of profit or any other commercial damages, including but not limited to special, incidental, consequential, or other damages.

For general information on our other products and services or for technical support, please contact our Customer Care Department within the United States at (800) 762-2974, outside the United States at (317) 572-3993 or fax (317) 572-4002.

Wiley also publishes its books in a variety of electronic formats. Some content that appears in print may not be available in electronic formats. For more information about Wiley products, visit our web site at www.wiley.com.

Library of Congress Cataloging-in-Publication Data is available.

ISBN-10 0-470-04000-9 ISBN-13 978-0-470-04000-3

Printed in the United States of America

 $10 \quad 9 \quad 8 \quad 7 \quad 6 \quad 5 \quad 4 \quad 3 \quad 2 \quad 1$

To my wife and best friend, Athalie, whose faith, love, and steadfast support has inspired, encouraged, and sustained me and our family.

Contents

Pr	reface	ix
A	cknowledgments	xi
1.	Light-Microscopic (LM)	
	Neurohistology	1
2.	Electron-Microscopic (EM)	
	Neurohistology	21

3. Skull, Meninges, and Spinal Cord	33
4. Gross Anatomy of the Brain	47
5. Sectional Anatomy of the Brain	67
6. Introduction to Brain	
Imaging/MRIs	77
Index	

Preface

'I his computer-based program is intended to present what is considered that every medical student should know about neuroanatomy taught in wet laboratory sessions in a first-year medical neuroscience course. The program does not purport to be an exhaustive presentation of this subject material as this is no longer feasible with the constraints of time in the current trend to compress medical school courses. Our medical students have a second-year course in which the pathology of the brain is discussed more extensively.

The study begins with a presentation of essential light-microscopic and electron microscopic neurohistology that the student needs to know in order to understand the substrate of cellular and molecular neuroscience underlying the bioelectrical and neurochemical functioning of the central nervous system (CNS). Although medical students are exposed to the skull and meninges in gross anatomy, they are reviewed in this program so the student is reminded of the bony environment of the brain, the foramina traversed by cranial nerves, and compartmentalization of the cranial vault resulting from meningeal partitions, to gain an understanding of the physical impediments within the cranium for the growth and expansion of space-occupying tumors. Next, the program provides a study of the gross and sectional anatomy of the CNS to help the student develop an adequate structural vocabulary for the subsequent study of the connections and functions of the brain and the consequences of injury or disease. The introduction to brain imaging is intended primarily to show the correlation of magnetic resonance imaging (MRI) with sectional brain anatomy. Images of lesions and tumors in MRIs are provided to motivate the student to determine what brain structures are affected in the pathology, and lead them to a prediction and diagnosis of associated clinical neurological deficits.

The author gratefully acknowledges the generous contribution of Dr. John T. Povlishock, Professor and Chair of the VCU Department of Anatomy and Neurobiology, to this project in providing the electron micrographs used for the images in Chapter 2 and several of the gross brain dissections in Chapter 4. The artistic talent of Dr. Carole Christman, medical illustrator, was responsible for the beautiful line drawings.

Light-Microscopic (LM) Neurohistology

The central nervous system (CNS) consists of the brain and spinal cord. The peripheral nervous system (PNS) consists of 12 pairs of cranial nerves, 31 pairs of spinal nerves, nerve plexuses (brachial, lumbosacral), and emerging peripheral nerves.

Neural tissue consists of two general categories of cells: **neurons** and **supportive elements**. There is no connective tissue within the brain and spinal cord except near their surface surrounding blood vessels that invade from the meninges. Otherwise the space between neurons is occupied by the processes of neuroglia.

In the CNS, neurons constitute about 10% of the cells (probably 10 billion), and supportive elements (**neuroglia**) constitute about 90%. The neuroglia are **astrocytes**, **oligo-dendrocytes**, and **microglia**.

NEURONS: UNIPOLAR, BIPOLAR, MULTIPOLAR

There are three morphological types of neurons: **unipolar**, **bipolar**, and **multipolar**. All **three types are found in the PNS**, but there are **only multipolar neurons in the CNS**.

Unipolar neurons (Figs. 1.1a-d) are general sensory: somatic sensory neurons from receptors in skin and muscle, and visceral sensory neurons from receptors in the gut and

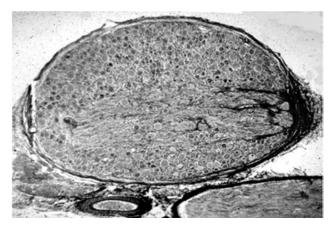

Figure 1.1*a* Dorsal root ganglion containing unipolar neurons.

Digital Neuroanatomy, by George R. Leichnetz Copyright © 2006 John Wiley & Sons, Inc.

2 Chapter 1 Light-Microscopic (LM) Neurohistology

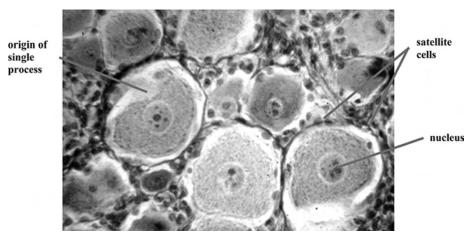

Figure 1.1*b* Unipolar neurons in dorsal root ganglion.

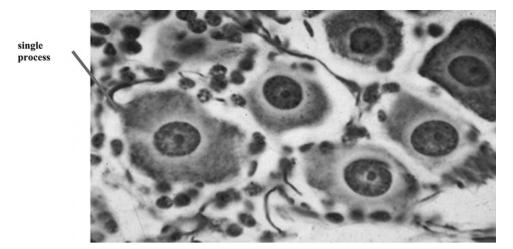

Figure 1.1c Unipolar neurons in dorsal root ganglion, silver.

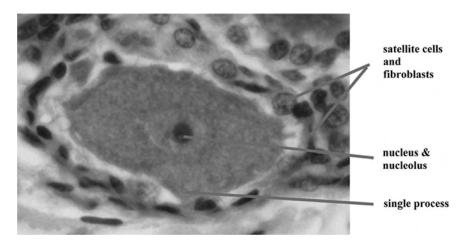

Figure 1.1*d* Unipolar neuron in dorsal root ganglion Hematoxylin and eosin (H & E). Oil immersion.

large blood vessels. They have a round cell body with central nucleus and have a single major process that comes off the cell body. Since the single process immediately divides into a peripheral process that goes out to the receptor and a central process that carries the sensory information into the CNS, unipolar neurons are sometimes referred to as "pseudounipolar." While both processes are histologically "axons," the peripheral process functions like a dendrite, conducting sensory information toward the cell body. Their cell bodies are found in **dorsal root ganglia** and **cranial sensory ganglia**. The larger cell bodies are somatic, while the smaller ones are associated with visceral sensation. Unipolar neurons are derived embryologically from neural crest.

Bipolar neurons are special sensory (associated with special senses). Their cell bodies are found in the retina, vestibular, and cochlear ganglia and the olfactory epithelium. They typically have an ovoid cell body and two processes: a peripheral and central process. While the retina develops as an outgrowth of the embryonic diencephalon, the bipolar neurons of the vestibular and cochlear ganglia and the olfactory epithelium develop from specialized regions of neuroepithelium on the surface of the embryo known as placodes.

Bipolar neurons are present in three layers of the **retina** (Fig. 1.2a,b). Neurons in the outer nuclear layer of the retina have **rods** and **cones** on their peripheral processes, which contain visual pigments and are receptive to light/dark or color, respectively. Ganglion cells give rise to the axons of the optic nerve.

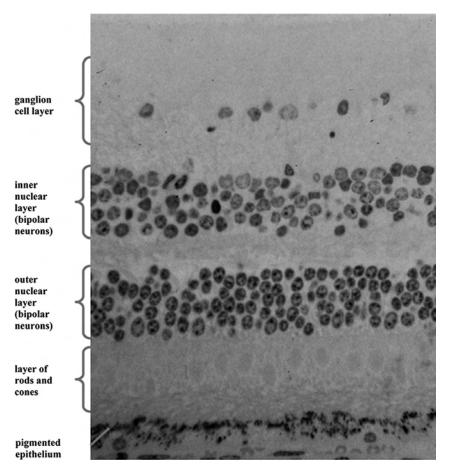

Figure 1.2*a* Bipolar neurons in the retina.

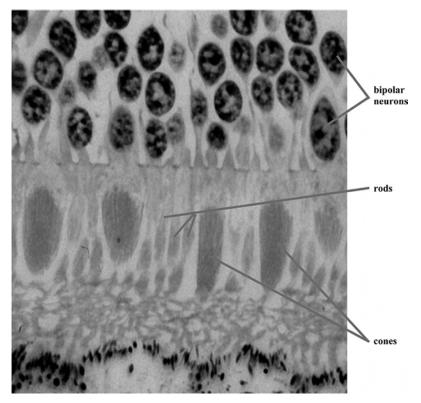

Figure 1.2*b* Rods and cones on the peripheral processes of bipolar neurons in the outer nuclear layer of the retina.

Bipolar neurons are also found in the **cochlear** (spiral) **ganglion in the cochlea of the inner ear** (Fig. 1.2c,d). Their peripheral processes end in auditory receptor hair cells in the organ of Corti, and their central processes join the auditory division of the vestibulocochlear nerve [cranial nerve (CN. VIII)] to reach the brainstem. Bipolar neurons are also

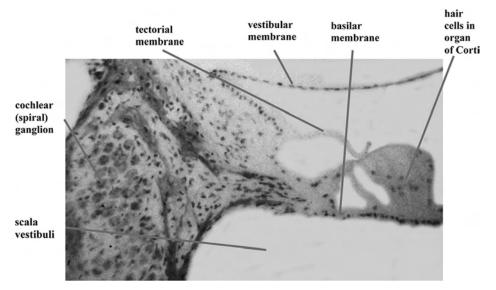

Figure 1.2c Bipolar neurons in the cochlear (spiral) ganglion.

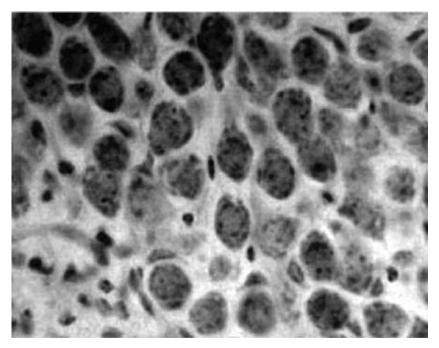

Figure 1.2d Bipolar neurons in cochlear ganglion.

found in the *vestibular ganglion* (Fig. 1.2e) associated with receptors in the ampullae of the semicircular canals and maculae of the otolith organs (saccule and utricle). Their central processes join the vestibular division of the vestibulocochlear nerve (CN. VIII).

Multipolar neurons in the PNS are found in autonomic ganglia (e.g., sympathetic chain ganglia, preaortic ganglia) and the adrenal medulla.

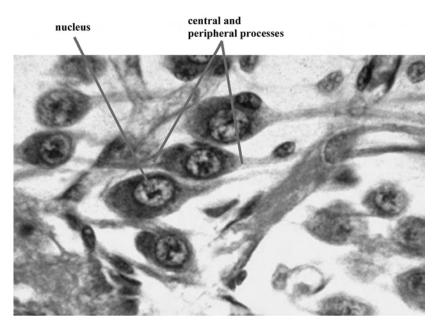

Figure 1.2e Bipolar neurons in vestibular ganglion.

CNS multipolar neurons are of a wide variety of size and shape, for example, motor neurons of the ventral horn of the spinal cord (Fig 1.3a–c) pyramidal cells of the cerebral cortex (Fig. 1.3d,e), and Purkinje cells of the cerebellar cortex (Fig. 1.3f–h).

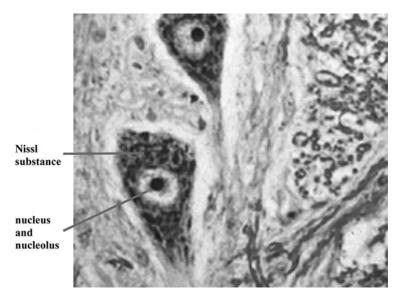

Figure 1.3a Motor neurons in spinal cord ventral horn. Luxol fast blue/cresyl violet.

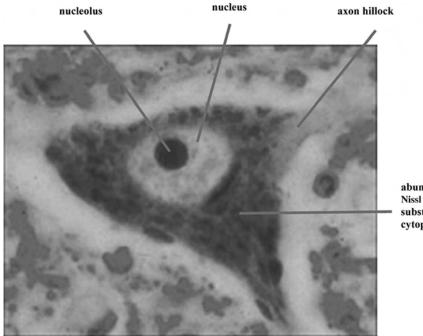

abundant Nissl substance in cytoplasm

Figure 1.3b Multipolar motor neuron in spinal cord ventral horn.

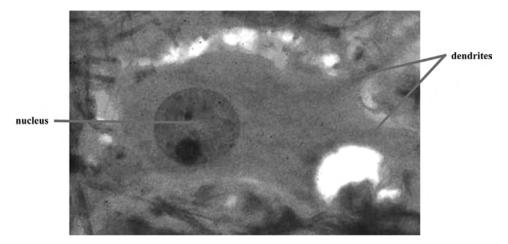

Figure 1.3c Anterior horn motor neuron. Silver.

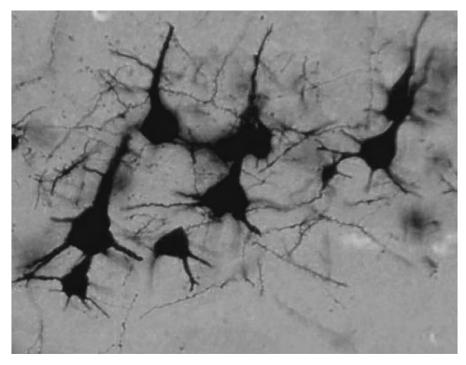

Figure 1.3d Multipolar pyramidal neurons in cerebral cortex. Silver.

8 Chapter 1 Light-Microscopic (LM) Neurohistology

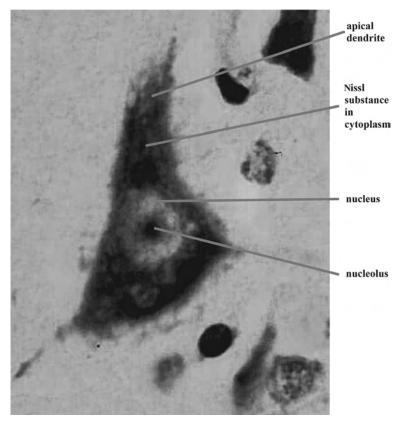

Figure 1.3e Multipolar pyramidal neuron. Luxol fast blue/cresyl violet.

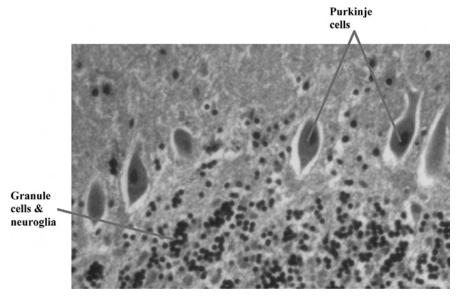

Figure 1.3f Multipolar Purkinje neurons in cerebellar cortex. H & E.

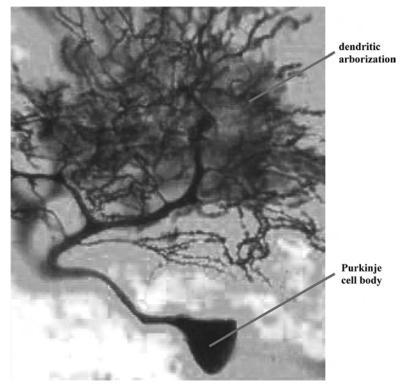

Figure 1.3g Multipolar Purkinje neuron in cerebellar cortex. Silver.

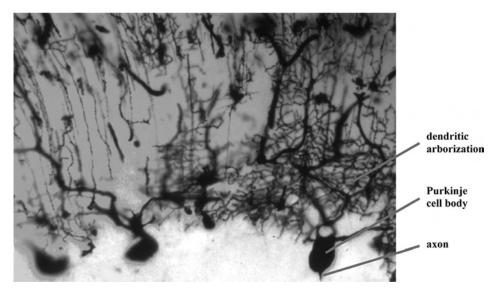

Figure 1.3h Multipolar cerebellar Purkinje neurons. Silver.

TYPICAL MULTIPOLAR NEURON

A typical neuron, such as a multipolar neuron of the ventral horn of the spinal cord, consists of a cell body (soma or perikaryon) with multiple tapering processes called **dendrites**, and a single long process of uniform diameter, the **axon**. The dendrites act like "antennae" receiving incoming bioelectrical signals, whereas the axon conducts the neural impulse away from the cell body and carries the signal to another neuron or to a muscle. The cell body of the neuron contains the **nucleus**, **nucleolus**, **mitochondria**, and abundant **Nissl substance** (rough endoplasmic reticulum, RER), **Golgi complex**, **lysosomes**, lipofuscin (pigment of age), and neuromelanin.

The region of origin of the axon from the soma lacks Nissl substance and is called the **axon hillock**. The axon terminates in relation to another neuron (or on a muscle) in a **synapse**. The axon terminal or bouton is not directly apposed to the postsynaptic membrane; there is a gap (**synaptic cleft**) between them. The impulse is conducted across the synapse by the release of neurochemical transmitters from **synaptic vesicles** that selectively affect ion channels in the postsynaptic membrane (**ionotropic**), resulting in depolarization (excitation) or hyperpolarization (inhibition), or have a neuromodulatory effect through second messengers (**metabotropic**).

Axons are typically insulated by a fatty sheath of myelin that consists of concentric wrappings of membranous extensions from oligodendrocytes (CNS) or Schwann cells (PNS). Myelination occurs in internodal segments between **nodes of Ranvier** along the course of an axon. The thicker the myelin sheath, the more rapid the conduction velocity of the nerve.

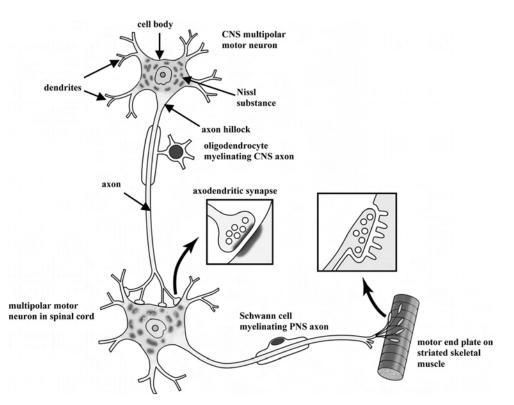

Figure 1.4 Typical multipolar neurons.

GRAY MATTER VS. WHITE MATTER

Gray matter in the CNS contains the cell bodies of neurons that are not surrounded with myelin. A cluster of cell bodies in the CNS is referred to as a **nucleus** (e.g., caudate nucleus, hypoglossal nucleus (Fig. 1.5a), and layers of cell bodies on the surface of the

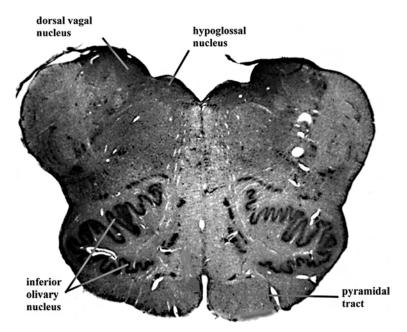

Figure 1.5a Cytoarchitecture. Medulla stained with cresyl violet shows nuclei (gray matter).

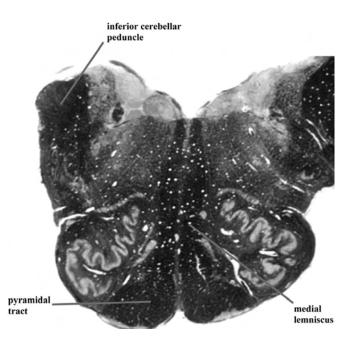

Figure 1.5b Myeloarchitecture. Medulla stained for myelin shows tracts (white matter).

cerebrum and cerebellum are referred to as a **cortex** (e.g., cerebral cortex, cerebellar cortex). Basophilic dyes, like cresyl violet, stain the Nissl substance in the cell bodies of neurons in neurons (or cortex) most darkly.

White matter in the CNS contains predominantly myelinated axons and is stained most darkly with myelin stains, like Weigert-Pal, and contains groups of axons that run together in **tracts** or **fasciculi** (Fig. 1.5b). The large regions of white matter of the outer portion of the spinal cord contain numerous tracts (Fig. 1.6a,b) and are referred to as

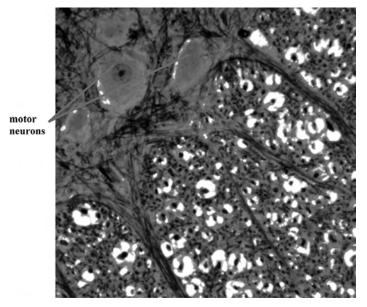

Figure 1.6a Spinal cord ventral horn and adjacent white matter.

myelinated axons



Figure 1.6b Myelinated axons in spinal cord white matter.

columns or **funiculi** (singular, funiculus). In the cerebrum, fascicles of myelinated fibers may surround or course through a structure forming **capsules** (e.g., internal capsule, external capsule) or **laminae** (e.g., internal medullary lamina of the thalamus). These structures are made up of myelinated axons, not connective tissue.

NEUROGLIA: PROTOPLASMIC AND FIBROUS ASTROCYTES, OLIGODENDROCYTES, AND MICROGLIA

CNS neuroglia are primarily of two types: **astrocytes** and **oligodendrocytes**, both of which are derived from embryonic neural ectoderm of the neural tube. A third type, **microglia**, is derived from embryonic mesoderm and transforms into phagocytes with brain injury. **Astrocytes** are positioned between neurons and capillaries and provide metabolic support for neurons. They surround synapses and can take up excess excitatory neurotransmitters to prevent neuronal damage. In the embryonic CNS, astrocytes also form glial planes that guide the structural development of the brain. Astrocytes send processes to capillaries, **perivascular end feet**, which cover at least 80% of capillary surface and augment the blood-brain barrier. The **blood-brain barrier** is predominantly a property of the capillary endothelium that selectively prevents substances from entering the brain. It has tight junctions (zonula occludens) that make it selectively permeable, preventing passive diffusion of large molecules.

Protoplasmic astrocytes are found predominantly in gray matter (Fig. 1.7a-c). In an H & E or cresyl violet-stained section they have nuclei that are larger and euchromatic, whereas oligodendrocytes have smaller spheroidal, densely stained nuclei, and are heterochromatic. In a silver-stained section protoplasmic astrocytes have a mossy ("tumble-weed") appearance.

Fibrous astrocytes are found predominantly in white matter (Fig. 1.8a–c) and have fewer, longer, less highly branched processes.

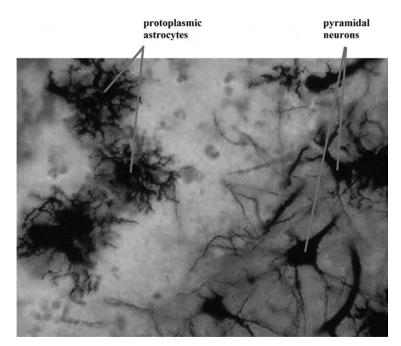

Figure 1.7a Protoplasmic astrocytes in cerebral cortex. Silver.

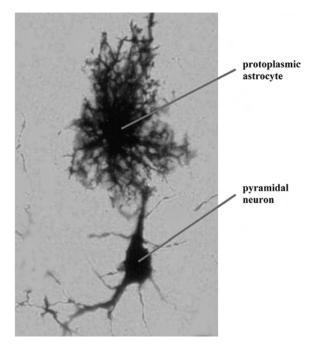

Figure 1.7b Protoplasmic astrocyte with pyramidal neuron. Silver.

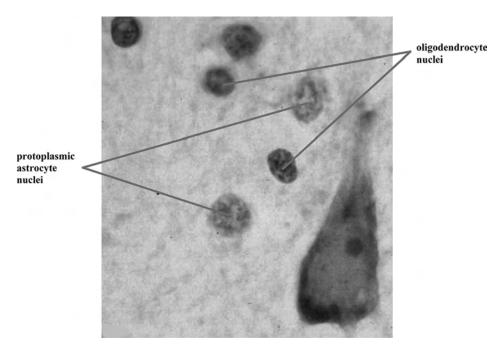

Figure 1.7c Cerebral cortex. Pyramidal cell with protoplasmic astrocyte and oligodendrocyte nuclei. Luxol fast blue/cresyl violet.

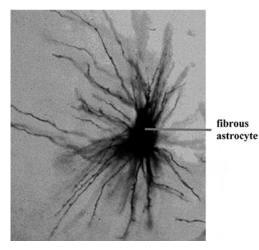

Figure 1.8a Fibrous astrocytes in subcortical white matter. Silver.

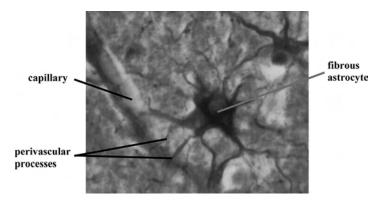

Figure 1.8b Fibrous astrocyte with perivascular end feet to capillary.

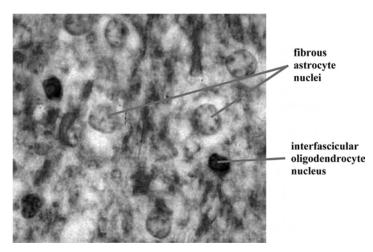

Figure 1.8c Subcortical white matter. Cresyl violet (CV). Fibrous astrocyte and oligodendrocyte nuclei.

16 Chapter 1 Light-Microscopic (LM) Neurohistology

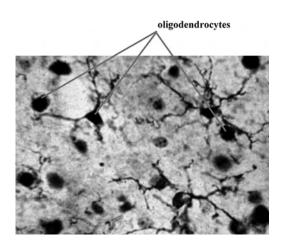

Figure 1.9a Oligodendrocytes.

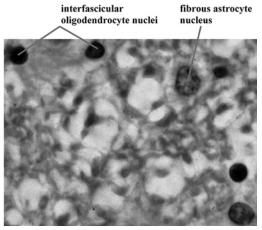

Figure 1.9b Oligodendrocyte and astrocyte nuclei in spinal cord white matter. H & E. Oil immersion.

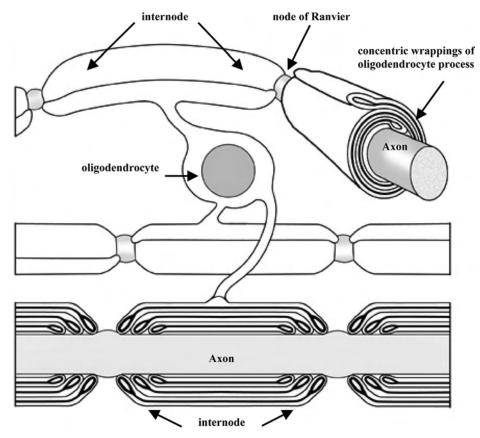

Figure 1.10a Oligodendrocytes myelinate CNS axons.

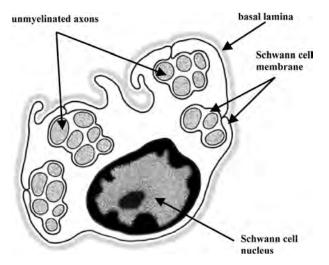

Figure 1.10b Unmyelinated PNS nerves where Schwann cell processes surround several axons without producing concentric lamellae.

Oligodendrocytes (Fig. 1.9a,b) myelinate CNS axons, whereas Schwann cells myelinate PNS axons. While oligodendrocytes may send out multiple processes that myelinate as many as 50 internodal segments, Schwann cells myelinate a single internode of a peripheral axon (Fig. 1.10a). In some cases a Schwann cell process may surround a group of axons without individually wrapping them (hence, no individual myelin sheath), which are therefore called **unmyelinated nerves** (Fig. 1.10b).

In an H & E stain at the LM level, **oligodendrocytes** have small spheroidal, densely stained heterochromatic nuclei (Fig. 1.11a,b).

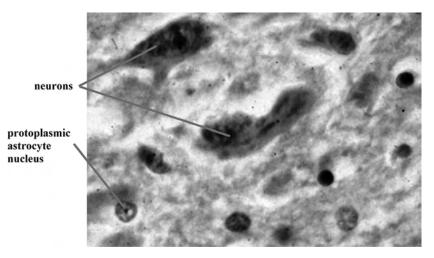

Figure 1.11a Protoplasmic astrocyte and oligodendrocyte nuclei in spinal cord gray matter. H & E.

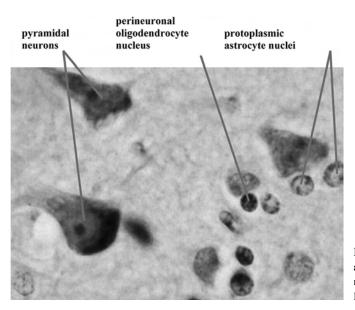

Figure 1.11*b* Protoplasmic astrocyte and oligodendrocyte nuclei in cerebral cortex. Luxol fast blue/cresyl violet.

PERIPHERAL NERVES: EPINEURIUM, PERINEURIUM, AND ENDONEURIUM

In the PNS, peripheral nerves are covered with connective tissue. **Epineurium** is loose connective tissue and surrounds the entire nerve (Fig. 12.a,b). The **perineurium** is denser connective tissue and surrounds individual fascicles of nerve fibers within the nerve. The **endoneurium** surrounds individual nerve fibers outside the myelin sheath. In an injured nerve where the axon and its myelin sheath degenerate (Wallerian degeneration), the remaining endoneurial tubes leave channels through which the peripheral nerve

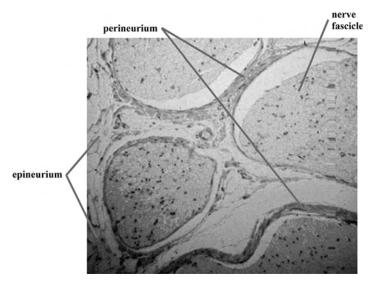

Figure 1.12a Peripheral nerve in cross section. H & E.

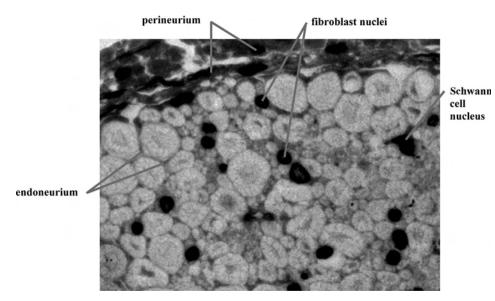

Figure 1.12*b* Fascicle of peripheral nerve in cross section showing myelinated axons with endoneurium, fibroblast and Schwann cell nuclei. H & E. Oil immersion.

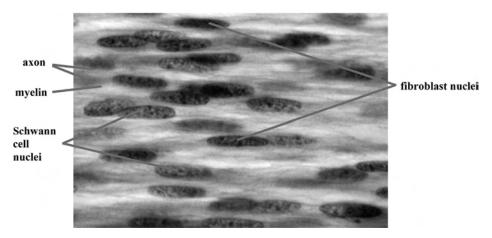

Figure 1.12c Peripheral nerve longitudinal section showing fibroblast and Schwann cell nuclei. H & E.

can regenerate. Within the nerve **fibroblast nuclei** that synthesize the connective tissue collagen fibers are elongated, whereas the **Schwann cell nuclei** that produce the myelin are plump (Fig. 1.12c).

Electron-Microscopic (EM) Neurohistology

NEURONAL SOMA (CELL BODY) AND ORGANELLES (RER, GOLGI COMPLEX, MITOCHONDRIA, LYSOSOMES, LIPOFUSCIN)

The **neuron cell body** (soma) contains the **nucleus** and **nucleolus**, and its cytoplasm contains abundant organelles, including **rough endoplasmic reticulum** (which represents

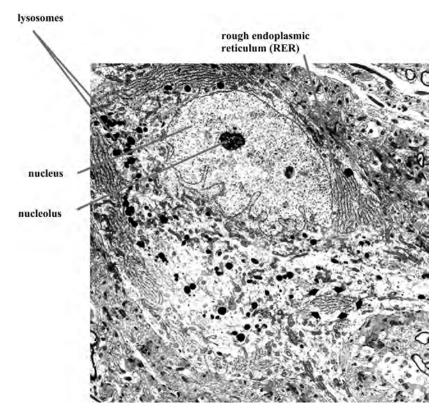

Figure 2.1*a* EM neuronal cell body with organelle-rich cytoplasm, prominent rough endoplasmic reticulum (RER, Nissl substance), lysosomes, and mitochondria.

Digital Neuroanatomy, by George R. Leichnetz Copyright © 2006 John Wiley & Sons, Inc.

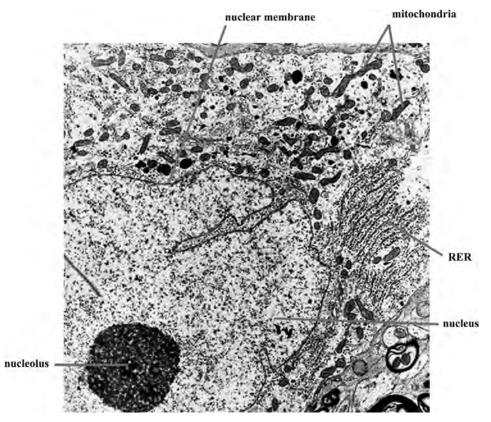

Figure 2.1*b* EM neuronal soma with nucleus, nucleolus, and cytoplasm with rough endoplasmic reticulum (RER), mitochondria, and lysosomes.

Nissl substance at the LM level) **mitochondria**, **lysosomes**, and **lipofuscin** (pigment of age) (Fig. 2.1a–d). The **Golgi complex** is in a perinuclear location and is contiguous with the RER (Fig 2.1d). It concentrates neuronal products into vesicles.

DENDRITES: NEUROTUBULES AND NEUROFILAMENTS

Dendrites are tapering processes that come off the cell body. The proximal portion of primary dendrites may be seen in continuity with the soma and may contain some RER and mitochondria in addition to the neuron's principal cytoskeletal elements, the **neurotubules** (microtubules) and **neurofilaments** (Fig. 2.2a,b). Smaller secondary or tertiary dendritic profiles often represent sites for the termination of axons from other neurons, **axodendritic synapses**.

DENDRITIC SPINES

Secondary and tertiary dendrites are usually studded with **dendritic spines** (Fig. 2.3a,b), which are chalice-like structures that increase dendritic surface area and offer sites for additional input to the neuron through **axodendritic synapses** (Fig. 2.4a).

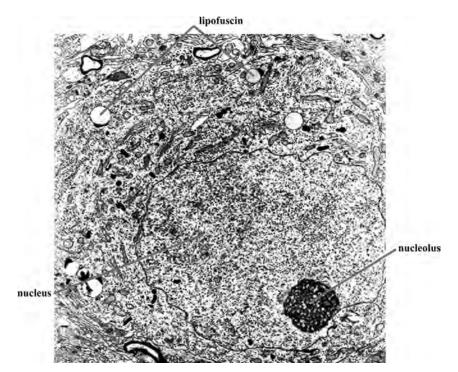

Figure 2.1c Neuronal soma with lipofuscin (pigment of age).

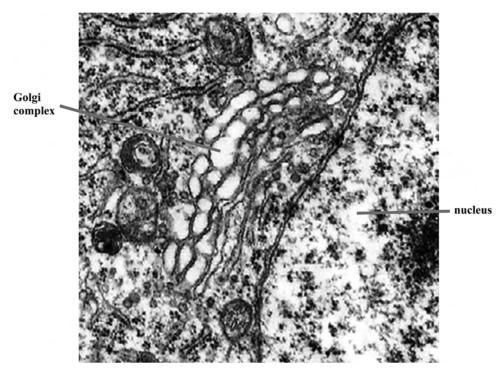

Figure 2.1*d* EM Golgi complex contiguous with RER in a perinuclear location.

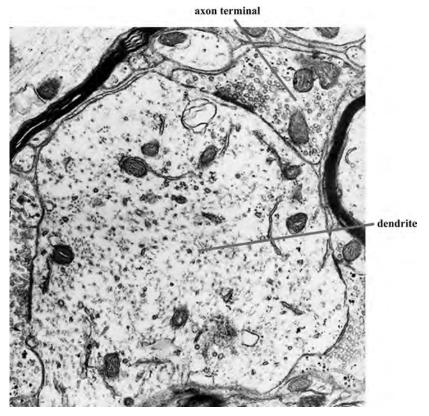

Figure 2.2a EM dendrite with mitochondria, neurotubules, and neurofilaments.

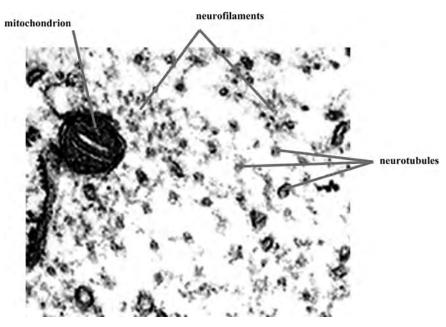

Figure 2.2b EM dendritic neurotubules and neurofilaments.



Figure 2.3a EM dendrite with spine receiving axospinous terminal.

Axon terminals or boutons contain abundant mitochondria and synaptic vesicles and typically end in synapses that show **pre- and postsynaptic densities**. Where these densities are heavier on the postsynaptic membrane, the synapse is **asymmetric**. Where the densities are roughly equivalent, the synapse is **symmetric**. Typically asymmetric synapses contain predominantly **translucent** (clear) **round vesicles** that

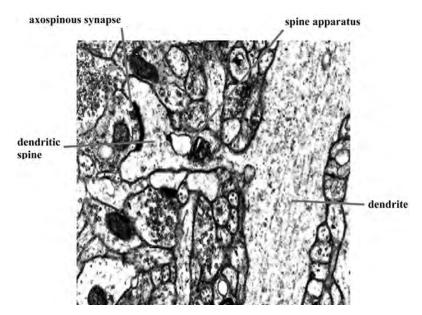

Figure 2.3b EM dendritic spine with spine apparatus and smooth ER.

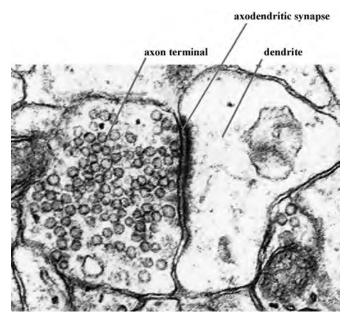

Figure 2.4a EM axodendritic synapse with clear round synaptic vesicles.

contain excitatory neurotransmitters (such as glutamate, aspartate) and are **excitatory** (Fig. 2.4a). Symmetric synapses contain predominantly **translucent** (clear) **flattened vesicles** that contain inhibitory neuro- transmitters [such as gamma aminobutyric acid (GABA), glycine] and are **inhibitory** (Fig. 2.4b). Axon terminals with round **dense**

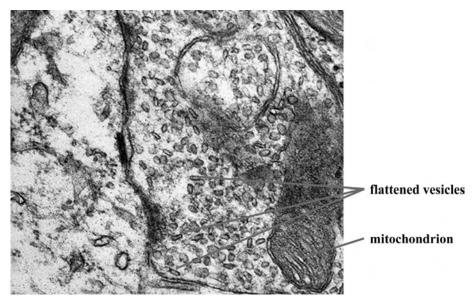

Figure 2.4b EM axon terminals containing clear flattened synaptic vesicles.

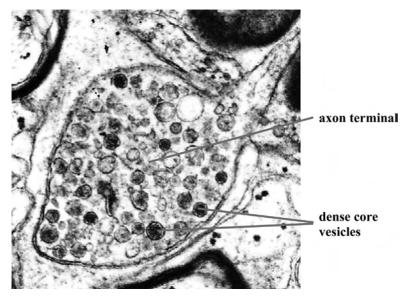

Figure 2.4c EM axon terminal containing dense core synaptic vesicles.

core vesicles (Fig. 2.4c) that contain biogenic amines (such as norepinephrine, dopamine, serotonin) are usually **neuromodulatory** (metabotropic).

PROTOPLASMIC AND FIBROUS ASTROCYTES

At the EM level, **protoplasmic astrocytes** are located in gray matter between neuronal cell bodies and have organelle-rich cytoplasm with glycogen granules (Fig. 2.5a). **Fibrous astrocytes** found in white matter have a cytoplasm that typically contains abundant **glial filaments** (Fig. 2.5b).

INTERFASCICULAR OLIGODENDROCYTES

In the CNS the white matter contains large numbers of **myelinated axons** that are easily identifiable due to the black density of the concentric lamellae of the myelin sheath surrounding the axons (Fig. 2.6a). Occasionally an EM section fortuitously shows an **interfasicular oligodendrocyte**, the neuroglial cell that produces the myelin sheath. **Perineuronal oligo-dendrocytes** are close to the cell body where they myelinate the first segment of the axon (Fig. 2.6b).

SCHWANN-CELLS AND MYELINATED AND UNMYELINATED AXONS

In the PNS the peripheral nerves contain **Schwann cells** (neurilemmal cells) whose membranous extensions wrap the axon in concentric lamellae of **myelin** (Fig. 2.7a,b). The **major dense lines** of the myelin sheath are produced by the fusion of the inner

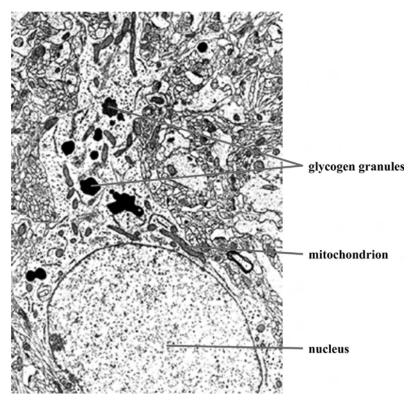

Figure 2.5a EM protoplasmic astrocyte with glycogen granules.

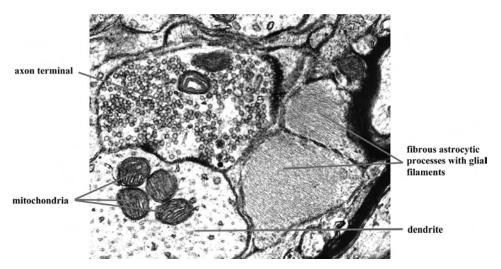

Figure 2.5b EM fibrous astrocyctic process next to axodendritic synapse.

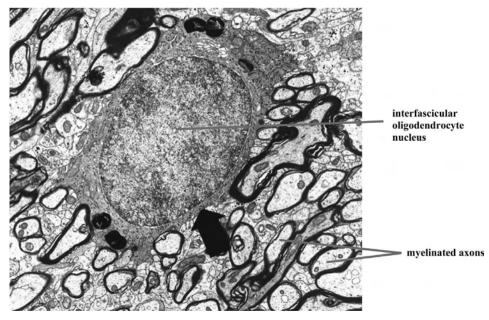

Figure 2.6a EM interfascicular oligodendrocyte in abundant myelinated axons.

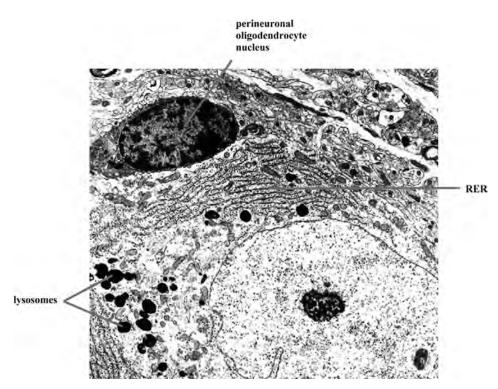

Figure 2.6b EM perineuronal oligodendrocyte adjacent to neuronal soma with abundant Nissl (REF)

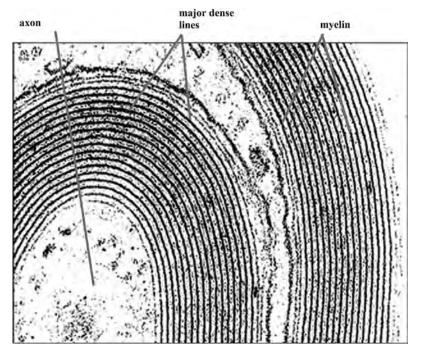

Figure 2.7*a* Myelinated axons in peripheral nerve with Schwann cells.

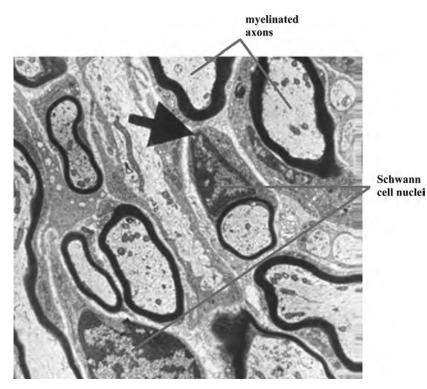

Figure 2.7b Myelinated axons in peripheral nerve with Schwann cells.

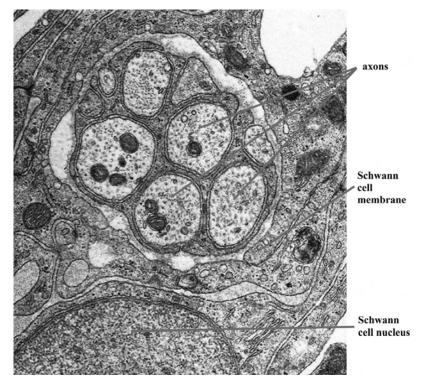

Figure 2.7c EM unmyelinated axons surrounded by Schwann cell membrane.

(cytoplasmic) leaflets of the Schwann cell membrane, and the **intraperiod lines** are produced by the fusion of the outer surfaces of the Schwann cell membrane.

In some cases a Schwann cell membrane invests multiple small axons without generating individual concentric wrappings of myelin. These **unmyelinated nerves** (Fig. 2.7c), however, are still insulated from each other and typically correspond to slow-conducting C fibers (carry pain).

Skull, Meninges, and Spinal Cord

ANTERIOR, MIDDLE, AND POSTERIOR CRANIAL FOSSAE AND CRANIAL FORAMINA

The interior of the cranial vault contains three depressions: the **anterior**, **middle**, and **posterior cranial fossae** (Fig. 3.1a). The anterior cranial fossa holds the inferior aspect

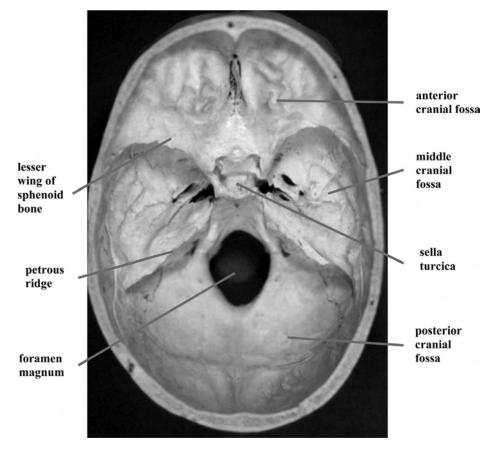

Figure 3.1*a* Skull interior showing anterior, middle, and posterior cranial fossae.

Digital Neuroanatomy, by George R. Leichnetz Copyright © 2006 John Wiley & Sons, Inc.

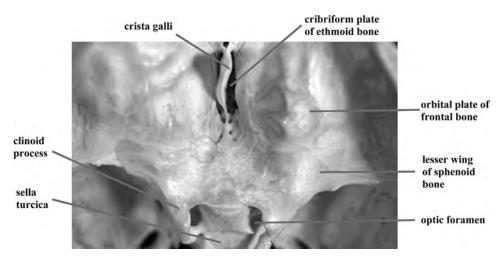

Figure 3.1b Anterior cranial fossa.

of the frontal lobes. The middle cranial fossa holds the poles of the temporal lobes. The posterior cranial fossa holds the cerebellum and brainstem.

On the midline of the anterior cranial fossa, the **cribriform plate of the ethmoid bone**, a perforated shelf of bone on either side of the **crista galli** (attachment for falx cerebri), transmits the **olfactory nerves** (**cranial nerve I**). The orbital plate of the frontal bone forms the roof of the orbit. The **lesser wings of the sphenoid bone** occupy the caudal end of the fossa (Fig. 3.1b).

In the middle cranial fossa, the superior aspect of the sphenoid bone, between the lesser wings of the sphenoid, contains the **optic foramina**, which transmit the **optic nerves (CN II)**. The adjacent **anterior clinoid processes** serve as attachments for the tentorium cerebelli. The **sella turcica** is a depression in the superior midline of the body of the sphenoid in which the **pituitary gland** rests. Just under the lesser wings, the wide

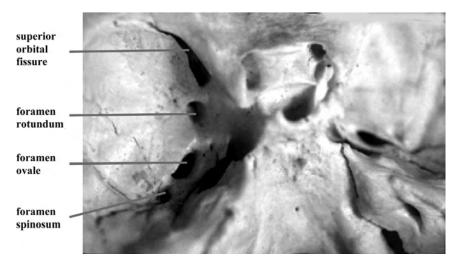

Figure 3.1c Middle cranial fossa.

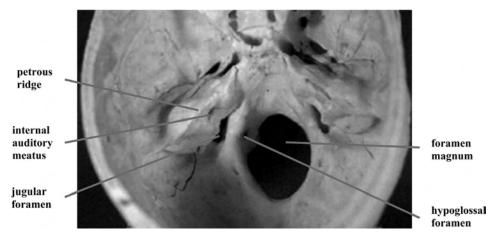

Figure 3.1*d* Posterior cranial fossa.

superior orbital fissure transmits the **oculomotor (CN III)**, **trochlear (CN IV)**, **and abducens (CN VI) cranial nerves**, three cranial nerves that innervate extraocular muscles, into the orbit. On the floor of the fossa on the sides of the body of the sphenoid, the **foramen rotundum** and **foramen ovale** transmit the **maxillary** and **mandibular divisions of the trigeminal nerve (CN V)**, respectively. The **foramen spinosum** transmits the middle meningeal artery, the principal blood supply of the dura mater (Fig. 3.1c).

The **petrous portion of the temporal bone** forms an elevated ridge that demarcates the middle from the posterior cranial fossa. Its **internal auditory meatus** transmits the **facial (CN VII)** and **vestibulocochlear (CN VIII) cranial nerves**. A channel-like depression for the **sigmoid sinus** in the lateral floor of the posterior cranial fossa ends into the **jugular foramen**, which transmits the **glossopharyngeal (CN IX)**, **vagus (CN X)**, and **spinal accessory (CN XI) cranial nerves** (Fig. 3.1d).

The **hypoglossal foramina**, which transmit the **hypoglossal nerves** (CN XII), are openings on either side of the large **foramen magnum** through which the caudalmost brainstem, the medulla, connects to the cervical spinal cord. The foramen magnum also transmits the **spinal accessory nerves** (CN XI) and **vertebral arteries**.

DURA MATER, DURAL REFLECTIONS, AND DURAL SINUSES

The **dura mater**, the toughest outer layer of the meninges, consists of two layers. An outer layer, the periosteal layer, forms the periosteum on the inside of the skull. **There is no epidural space in the skull**. The middle meningeal artery, the principal blood supply of the dura, courses within the periosteal layer and if torn the blood dissects between the bone and the dura (epidural hematoma) (Fig. 3.2a,b).

Its inner layer, the meningeal layer, gives rise to dural reflections (shelflike membranous partitions of dura) that extend into the brain. The **falx cerebri** extends into the longitudinal fissure, separating the two cerebral hemispheres (Fig. 3.3).

The **tentorium cerebelli** extends forward from the occiput to attach rostrally to the two petrous ridges and the **clinoid processes** of the sphenoid forming a roof over the posterior cranial fossa, and separating its contents (cerebellum and brainstem) from the inferior aspect of the occipital lobes (Fig. 3.4a). Rostrally, a large U-shaped opening,

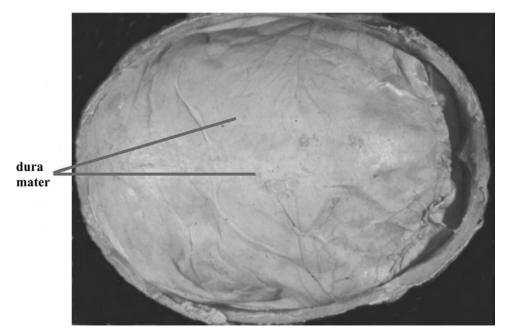

Figure 3.2a Craniectomy exposing dura mater.

the **tentorial notch** (or incisure) transmits the midbrain (rostralmost brainstem), connecting to the cerebrum in the "supratentorial compartment" of the skull (Fig. 3.4b). The **diaphragma sella** forms a roof over the sella turcica and has a small opening through which the pituitary stalk or infundibulum connects to the pituitary gland (Fig. 3.4a,b).

Dural sinuses are endothelial-lined venous channels between the layers of the dura mater. The **superior sagittal sinus** lies in the attached margin of the falx cerebri. Most



Figure 3.2b Reflected dura mater reveals arachnoid membrane.

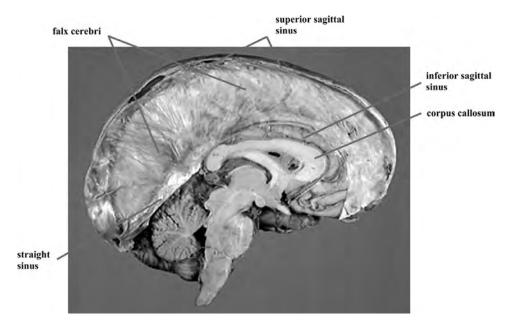

Figure 3.3 Falx cerebri is a major dural reflection between the cerebral hemispheres.

of the superficial **cerebral veins**, which run on the surface of the brain, traverse the subdural space (between arachnoid and dura) to drain into the superior sagittal sinus. The **inferior sagittal sinus** is in the free margin of the falx cerebri right above the corpus callosum. It is a tributary of the **straight sinus** in the attachment of the falx cerebri to the tentorium cerebelli and receives the **great cerebral vein of Galen**. The **transverse sinus** runs in the attached margin of the tentorium cerebelli and drains inferiorly into

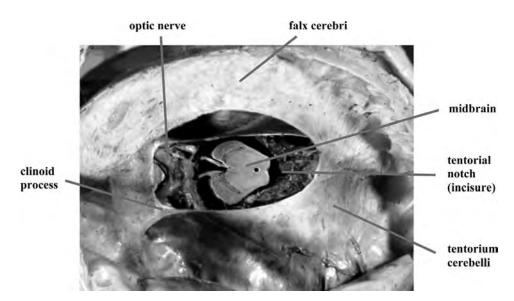

Figure 3.4*a* Tentorium cerebelli forms a roof over the posterior cranial fossa and has opening for brainstem.

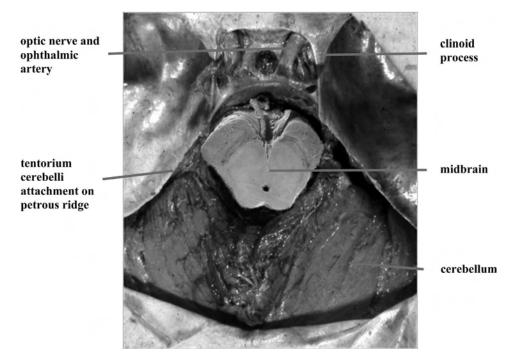

Figure 3.4b Tentorium cerebelli removed reveals contents of posterior cranial fossa (cerebellum and brainstem).

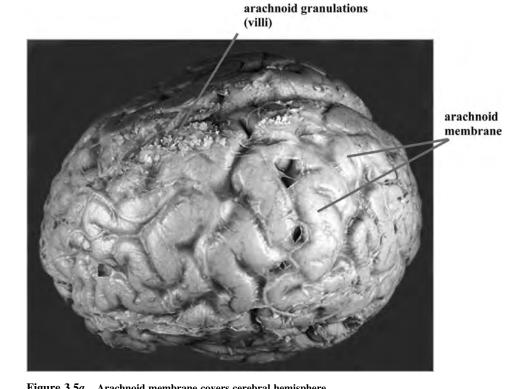

Figure 3.5a Arachnoid membrane covers cerebral hemisphere.

the **sigmoid sinuses**, which ultimately drain into the **internal jugular vein** (exits the skull through the jugular foramen).

ARACHNOID MEMBRANE AND ARACHNOID GRANULATIONS

The opaque **arachnoid membrane** covers the surface of the brain but does not dip into sulci. In the living brain it "floats" above the cerebrospinal fluid-filled **subarachnoid space**. In its superiormost portion on either side of the midline, **arachnoid granulations** or **villi** are tufts of the membrane that protrude into the lateral lacunae of the superior sagittal sinus, and it is through these structures that cerebrospinal fluid (CSF) is reabsorbed into the systemic venous circulation (Fig. 3.5a,b). The arachnoid is connected to the superficial **pia mater** by filamentous **arachnoid trabeculae** that traverse the subarachnoid space.

The **pia mater** is the innermost meningeal layer that follows the contours of the brain. It consists of a superficial **epipial layer** that contains the blood vessels (brain arteries and veins), and an inner **intimal layer** that forms the pia-glial limiting membrane of the brain with astrocytic processes. Since the arteries run in the superficial pia on the floor of the subarachnoid space, if they are damaged there would be blood in the CSF.

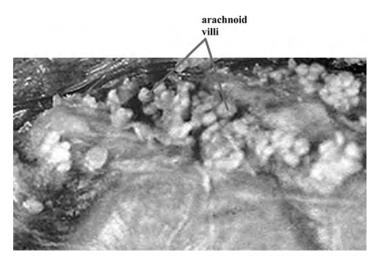

Figure 3.5*b* Arachnoid villi or granulations along dorsal margin protrude into superior sagittal sinus for reabsorption of CSF.

GROSS ANATOMY OF THE SPINAL CORD

The spinal cord is about 18 inches in length, extending from the level of the foramen magnum to approximately the L2 vertebral level. The spinal cord is enlarged at those levels that contribute to the innervation of the upper and lower extremities: the **cervical** and **lumbar enlargements**, respectively. The spinal cord tapers into a cone-shaped ending, the **conus medullaris**, which ends at vertebral level L2. Below this level an extension of the pia mater descends as the **filum terminale**.

At vertebral level S2 (the bottom of the **dural sac**) the filum terminale is surrounded with dura, then called the **coccygeal ligament**, which anchors the cord inferiorly to the coccyx. The spinal cord is anchored laterally by about 20 pairs of **denticulate ligaments** (see Fig. 3.8a), toothlike connective tissue extensions where the pia pierces the arachnoid

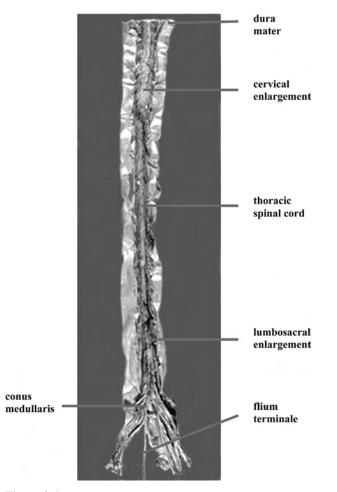

Figure 3.6a Spinal cord is about 18 inches in length.

to attach to the dura. They come off the cord horizontally from the midpoint of the lateral funiculus, providing the neurosurgeon with a landmark separating the posterolateral from the anterolateral quadrant (Fig. 3.6 a,b).

There are 31 pairs of **spinal nerves**: 8 cervical, 12 thoracic, 5 lumbar, 5 sacral, and 1 coccygeal, and 31 segments of the cord, each segment giving rise to a pair of spinal nerves. The dorsal and ventral roots come together to form the spinal nerve at the level of the intervertebral foramen of exit. Spinal nerves C1 through C7 exit above the vertebra of the same number. C8 exits below vertebra C7. Then spinal nerves T1 through coccygeal-1 exit below the vertebrae of the same number.

The spinal nerves in the cervical region exit nearly horizontally through intervertebral foramina at about the same level, but beginning in the thoracic region the dorsal and ventral roots descend to their foramen of exit. Since the spinal cord ends at vertebral level L2, dorsal and ventral roots from lower levels are significantly lengthened to reach their level of exit, forming an aggregation of rootlets that resembles a horse's tail, the **cauda equina** (see Fig. 3.9a).

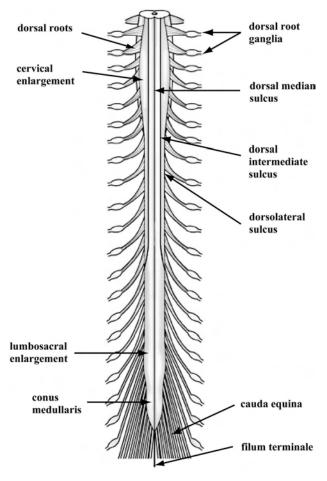

Figure 3.6b Spinal cord gross anatomy.

In the living cord CSF pressure in the subarachnoid space forces the arachnoid membrane against the inside of the dural sac so that it contains a large pool of CSF (**lumbar cistern**), which can be tapped in lumbar puncture. In this procedure, there is no spinal cord below vertebral level L2 that might potentially be damaged, and the nerve roots of the cauda equina in the dural sac deflect away from the needle.

The relative amount of white matter and gray matter in a cross section varies between levels of the spinal cord. In the cervical region the white matter is the greatest as its constitute tracts are at their largest. Sensory tracts get larger as one ascends the cord as contributions from progressively higher levels of the body are added. Motor tracts become smaller as one descends through the cord as projections are given off into the gray matter at progressively lower levels.

CERVICAL SPINAL CORD

In cross section the **cervical spinal cord** is ovoid and has the largest amount of white matter, the **dorsal**, **lateral**, and **ventral funiculi**. The **dorsal median sulcus**, extending

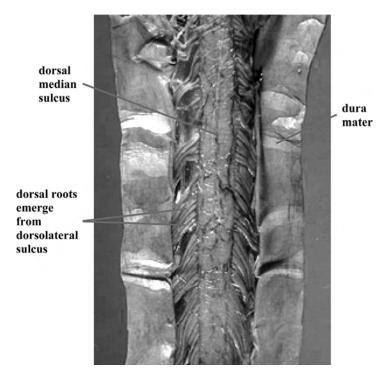

Figure 3.7*a* Cervical spinal cord with dura reflected.



Figure 3.7b Cervical spinal cord cross section.

into the cord as the **dorsal median septum**, divides the two dorsal funiculi (dorsal columns). In the cervical and upper thoracic regions the **dorsal funiculus** is divided by the **dorsal intermediate sulcus** into two major tracts: **fasciculus gracilis** and **cuneatus**. The **dorsal roots** emerge from the **dorsolateral sulcus**, whereas the **ventral roots** emerge from the **ventrolateral sulcus**. The deep **ventral median fissure** contains the **anterior spinal artery** (Fig. 3.7a). The **dorsal horn, intermediate zone**, and **ventral**

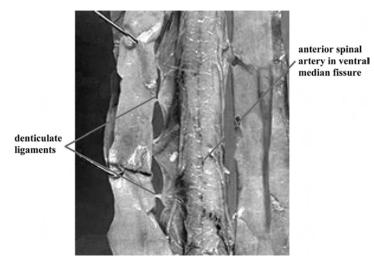

Figure 3.8a Thoracic spinal cord with dura reflected showing denticulate ligaments.

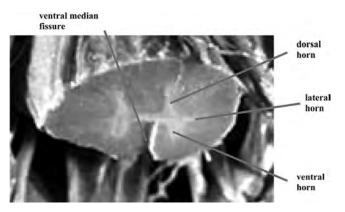

Figure 3.8b Thoracic spinal cord cross section.

horn of the spinal cord gray matter are enlarged because of the increased number of neurons involved with the innervation of the upper extremity (Fig. 3.7b).

THORACIC SPINAL CORD

In cross section the **thoracic spinal cord** is round and has the smallest amount of gray matter, which has an H-shaped configuration. In the upper thoracic cord the dorsal funiculus is divided by the dorsal intermediate sulcus into two tracts, but in the lower thoracic cord the sulcus is not present and the dorsal funiculus only contains the fasciculus gracilis. The **lateral horn** of the spinal cord gray matter is only present from T1 to L2 and thus is a prominent characteristic of the thoracic cord. It contains the intermediolateral nucleus (preganglionic sympathetic neurons).

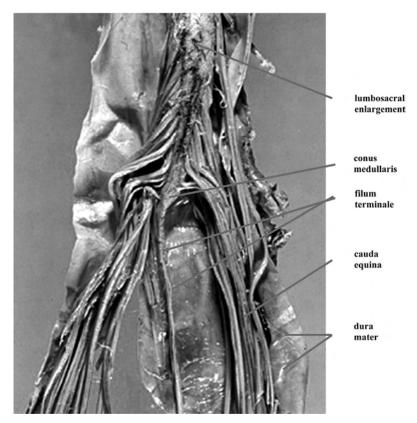

Figure 3.9a Lumbosacral spinal cord with cauda equina and filum terminale.

LUMBAR AND SACRAL SPINAL CORD

In cross section the **lumbar spinal cord** is round but larger in diameter than the thoracic cord because the lumbosacral enlargement is related to the innervation of the lower

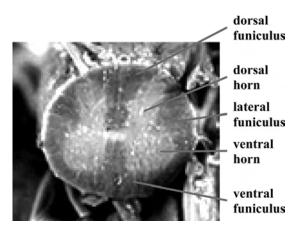

Figure 3.9b Lumbar spinal cord cross section.



Figure 3.9c Sacral spinal cord cross section.

extremity. The ventral horns are enlarged because they contain motor neurons to muscles of the leg. The amount of white matter is proportionately smaller than in higher regions of the cord because the sensory and motor tracts are diminished in size (Fig. 3.9b).

In cross section the **sacral spinal cord** (S1-S3) still contributes to the lumbosacral plexus and the innervation of the lower extremity and therefore has a significant amount of gray matter, but the white matter is minimal because the sensory and motor tracts are at their smallest (Fig. 3.9c).

Gross Anatomy of the Brain

CEREBRUM: SUBDIVISION INTO LOBES

The **cerebrum** has five lobes: **frontal**, **parietal**, **occipital**, **temporal**, and **insular**. In a lateral view of the brain, the **central sulcus** runs obliquely downward and forward from approximately the midpoint of the dorsal margin of the cerebral hemisphere, ending just before it reaches the lateral sulcus. It separates the **frontal lobe** from the **parietal lobe** (Fig. 4.1a,b) The **lateral sulcus** runs horizontally on the lateral surface separating the frontal and parietal lobes from the **temporal lobe**. There is no prominent sulcus delineating the parietal and temporal lobes from the **occipital lobe**, so an imaginary line is drawn from the **preoccipital notch**, an indentation on the inferior margin of the hemisphere, to the point where the parietooccipital sulcus crosses the dorsal midline.

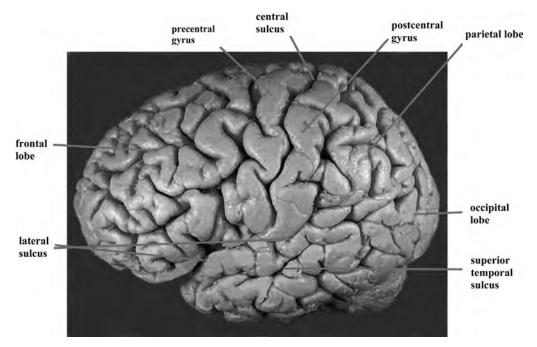

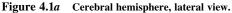

Digital Neuroanatomy, by George R. Leichnetz Copyright © 2006 John Wiley & Sons, Inc.

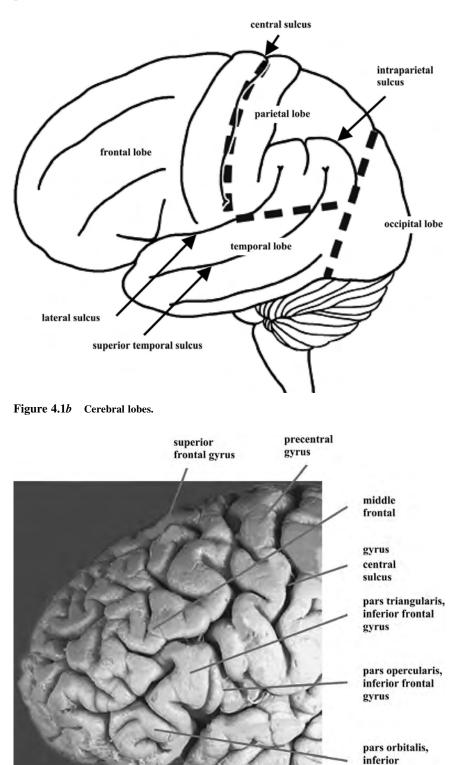

frontal gyrus

Figure 4.2 Frontal lobe.

FRONTAL LOBE

The **precentral gyrus**, the primary motor cortex, is the vertically running gyrus immediately in front of the central sulcus. It is the caudalmost gyrus of the frontal lobe. The remainder of the frontal lobe is made up of three gyri running horizontally perpendicular to the precentral gyrus, the **superior**, **middle**, and **inferior frontal gyri** separated by the **superior** and **inferior frontal sulci** (Fig. 4.2). The inferior frontal gyrus is subdivided into three parts: **pars opercularis**, **pars triangularis**, and **pars orbitalis**. In the left dominant hemisphere, the former two constitute **Broca's motor speech area**.

PARIETAL LOBE

The **postcentral gyrus**, the primary somatosensory cortex, is the vertically running gyrus immediately behind the central sulcus. It is the rostralmost gyrus of the parietal lobe. The remainder of the parietal lobe is made up by two lobules, the **superior** and **inferior parietal lobules**, separated by the **intraparietal sulcus** that runs horizontally perpendicular to the postcentral gyrus (Fig. 4.3). The inferior parietal lobule is further subdivided into two gyri: the **supramarginal gyrus**, surrounding the caudal end of the lateral sulcus, and the **angular gyrus**, surrounding

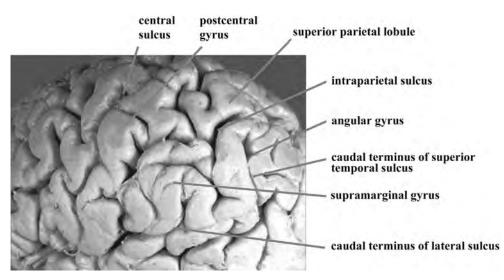

Figure 4.3 Parietal lobe.

the caudal end of the superior temporal sulcus. In the left dominant hemisphere, these two gyri make up part of **Wernicke's area**, a cortical area concerned with language comprehension.

INSULAR LOBE AND TEMPORAL LOBE

The **insular lobe** is hidden in the depths of the lateral sulcus (Fig. 4.4). The **superior transverse temporal gyri**, the primary auditory cortex, are two gyri that run obliquely across the superior aspect of the temporal lobe. The lateral aspect of the **temporal lobe**

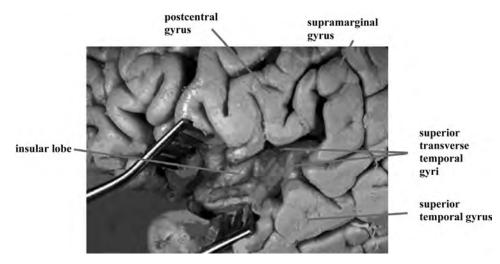

Figure 4.4 Insular lobe, deep within lateral sulcus.

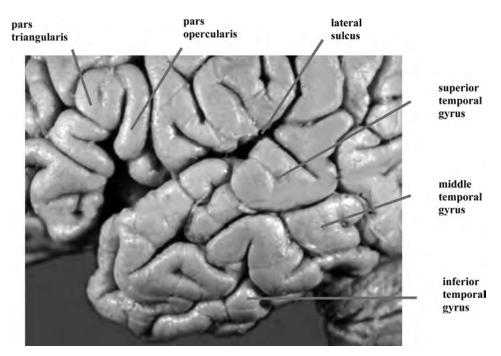

Figure 4.5 Temporal lobe.

shows three gyri parallel to the lateral sulcus, the **superior**, **middle**, and **inferior temporal gyri** separated by the **superior** and **middle temporal sulci** (Fig. 4.5).

OCCIPITAL LOBE

The lateral aspect of the **occipital lobe**, which lies caudal to the imaginary line drawn from the preoccipital notch to the dorsal margin of the hemisphere, shows **lateral occipital gyri**.

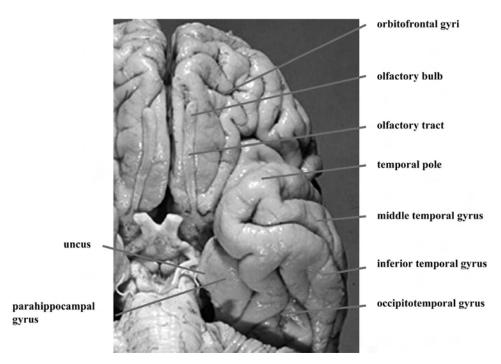

Figure 4.6 Inferior aspect of frontal and temporal lobes.

INFERIOR ASPECT OF FRONTAL AND TEMPORAL LOBES

The inferior aspect of the frontal lobe contains the **orbitofrontal gyri**, and the **olfactory bulb** and **tract** (associated with cranial nerve I) (Fig. 4.6). The inferior aspect of the temporal lobe from lateral to medial shows the **inferior temporal gyrus**, **inferior temporal sulcus**, **occipitotemporal gyrus**, **collateral sulcus**, and **parahippocampal gyrus**. The **uncus** is an elevation on the medial aspect of the parahippocampal gyrus that overlies the amygdala and rostral part of the hippocampus. This gyrus lies along the margin of the tentorial notch such that with an expanding mass in the supratentorial compartment the uncus herniates through the opening (uncal herniation) compressing the midbrain.

DIENCEPHALON AND MIDBRAIN

The ventral aspect of the diencephalon contains the **optic nerves (CN II)**, **optic chiasm**, and **optic tracts**, as well as **tuber cinereum** (elevation on the ventral aspect of the hypothalamus) and **mammillary bodies** (Fig. 4.7).

The ventral aspect of the **midbrain** contains the **cerebral peduncles** and the depression between them, the **interpeduncular fossa**, from which the **oculomotor nerves** (CN III) emerge. The **trochlear nerves** (CN IV), which exit from the dorsal aspect of the midbrain, course ventrally around the cerebral peduncles to join the oculomotor nerves en route to the orbit where they supply extraocular muscles.

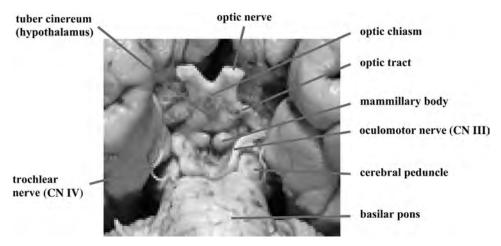

Figure 4.7 Ventral aspect of diencephalon and midbrain.

PONS AND MEDULLA

The ventral aspect of the **pons** contains the **basilar pons** and the large bundles that connect it to the cerebrellum, the **middle cerebellar peduncles**. The large **trigeminal nerves** (**CN V**) come off the lateral part of the basilar pons.

The **pontomedullary junction** is a line that delineates the basilar pons from the **medulla**. The **abducens nerves (CN VI)** exit the pontomedullary junction in line with the preolivary sulcus. More laterally the **facial (CN VII)** and **vestibulocochlear (CN VIII) cranial nerves** emerge from the **cerebellopontine angle** next to the **flocculus** of the cerebellum (Fig. 4.8).

On the ventral aspect of the medulla the **medullary pyramids** (containing the pyramidal tracts) run vertically on either side of the **ventral median fissure**, which is interrupted by the crossing of the tracts in the **pyramidal decussation**. The pyramids are separated from the **olives** by the **preolivary sulcus** from which the roots of the **hypo-glossal nerves** (CN XII) emerge. The **glossopharyngeal** (CN IX) and **vagus** (CN X) **nerves** exit from the postolivary sulcus.

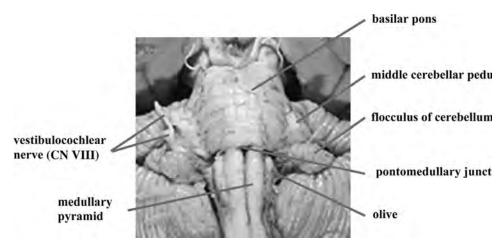

Figure 4.8 Ventral aspect of pons and medulla.

CEREBELLUM AND CEREBELLAR PEDUNCLES

The **cerebellum** has three lobes: **anterior lobe, posterior lobe,** and **flocculonodular lobe**. Each of the lobes has a midline portion in the **vermis** and a lateral portion, **hemisphere**. The **primary fissure** separates the anterior and posterior lobes (Fig. 4.9a). The **prenodular fissure** (posterolateral fissure in hemisphere) separates the posterior lobe from the flocculonodular lobe. The cerebellar vermis has 10 sublobules (Fig. 4.9b,c).

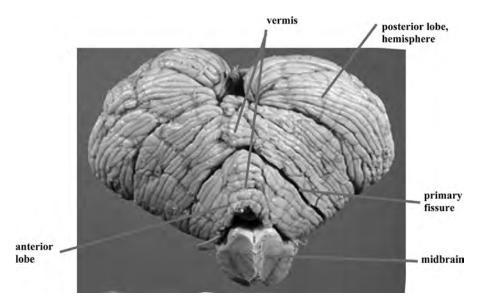

Figure 4.9a Superior aspect of cerebellum with midbrain.

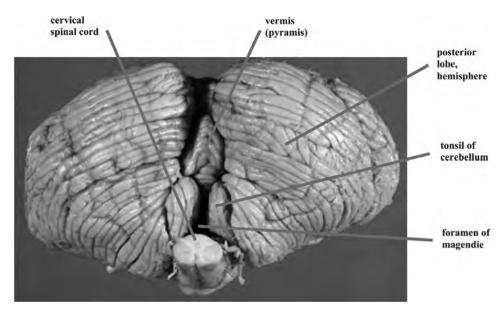

Figure 4.9b Inferior aspect of cerebellum with cervical spinal cord.

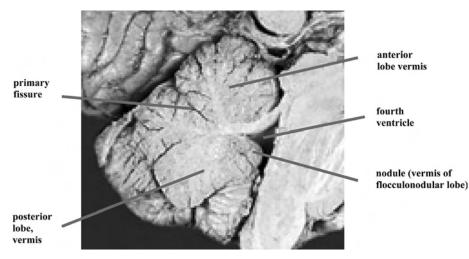

Figure 4.9c Midsagittal view of cerebellar vermis.

The cerebellar peduncles are large bundles that connect the cerebellum to the brainstem and carry cerebellar tracts. The **superior cerebellar peduncle** connects the cerebellum to the midbrain. The **middle cerebellar peduncle** connects the cerebellum to the pons (Fig. 4.10). The **inferior cerebellar peduncle** connects the cerebellum to the medulla.



Figure 4.10 Cerebellar peduncles with anterior lobe hemisphere removed.

BRAINSTEM (CEREBRAL CORTEX AND CEREBELLUM REMOVED)

Removing the cerebral cortex and subcortical white matter, and the cerebellum exposes the dorsal aspect of the **thalamus** and **brainstem** (Figs. 4.11,4.12).

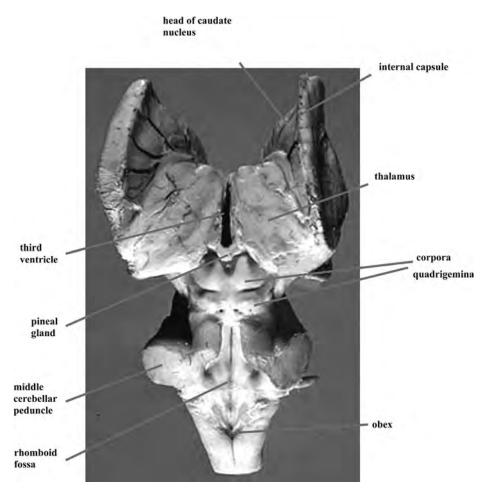

Figure 4.11 Dorsal view of basal ganglia, thalamus, and brainstem with cerebral cortex and cerebellum removed.

DIENCEPHALON (THALAMUS, PINEAL GLAND)

The two thalami lie on either side of the midline **third ventricle** (Fig. 4.13). The **stria ter-minalis** (and terminal vein) run in a groove in the floor of the lateral ventricle and delineate the thalamus from the **caudate nucleus**. The **internal capsule** separates the caudate nucleus from the **putamen**. The **pineal gland** and **habenula** are part of the epithalamus that come off the caudal superior end of the third ventricle.

MESENCEPHALON (MIDBRAIN)

The dorsal aspect of the **midbrain** contains four elevations, the **corpora quadrigemina**, which include the paired **superior** and **inferior colliculi** (Fig. 4.14). The **trochlear nerves** (**CN IV**) exit from tiny openings in the anterior medullary velum just behind the inferior colliculi.

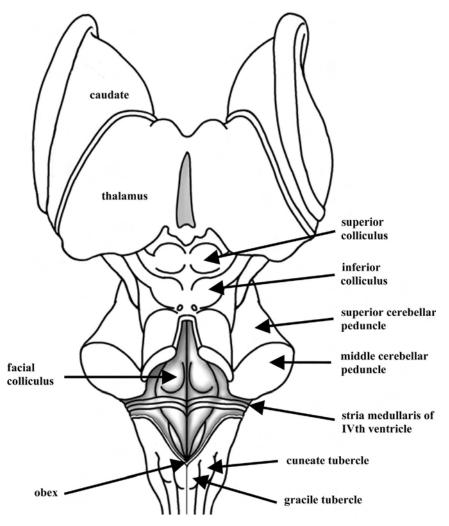

Figure 4.12 Dorsal aspect of thalamus and brainstem.

PONS AND MEDULLA, RHOMBOID FOSSA

The **anterior medullary velum** is a thick membrane that connects the two superior cerebellar peduncles, forming a roof over the rostral part of the **fourth ventricle**. The floor of the fourth ventricle is the diamond-shaped **rhomboid fossa** (Fig. 4.15). Striations (**stria medullaris of the fourth ventricle**) run horizontally dividing the rhomboid fossa into two triangles: a rostral triangle over the pons and a caudal triangle over the medulla. The **dorsal median sulcus** is a midline groove running rostrocaudally in the rhomboid fossa, caudally contiguous with the same sulcus in the dorsal aspect of the spinal cord. The **sulcus limitans** is a groove somewhat more lateral, a remnant of the embryonic sulcus limitans, separating medial motor nuclei from sensory nuclei on the floor of the fossa. The **facial colliculi** are elevations that lie in the caudal dorsal pons between the dorsal median sulcus and sulcus limitans, produced by the facial nerve coursing over the abducens nucleus. The **obex** is the caudalmost point of the rhomboid fossa.

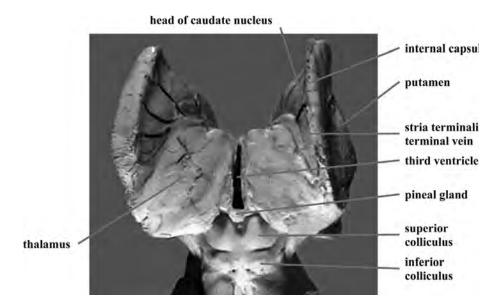

Figure 4.13 Dorsal aspect of thalamus and basal ganglia with midbrain.

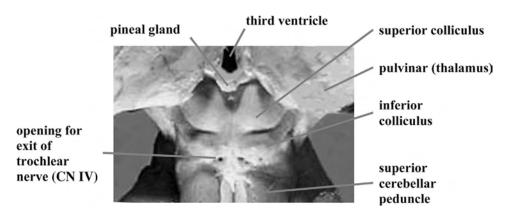

Figure 4.14 Dorsal aspect of midbrain.

The dorsal aspect of the **medulla** contains the **gracile tubercle** (or clava) overlying the nucleus gracilis and the **cuneate tubercle** overlying the cuneate nucleus (Fig. 4.16). The **fasciculus gracilis** is a tract that continues rostrally from the dorsal columns of the spinal cord to terminate in the nucleus gracilis. The **fasciculus cuneatus**, separated from the fasciculus gracilis by the dorsal intermediate sulcus, terminates in the nucleus cuneatus.

CRANIAL NERVES

With the superficial pia mater and blood vessels intact, the **cranial nerves** are visualized more naturally, including the **olfactory tract** (associated with CN I), **optic nerve** (CN II) and **optic chiasm** with adjacent internal carotid artery immediately rostral to the tuber cinereum of the hypothalamus, the **oculomotor nerve** (CN III) emerging from the interpeduncular fossa between the posterior cerebral and superior cerebellar arteries, the large

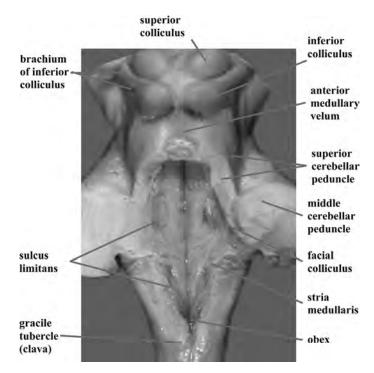

Figure 4.15 Dorsal aspect of brainstem with cerebellum removed, showing floor of fourth ventricle (rhomboid fossa) above pons and medulla.

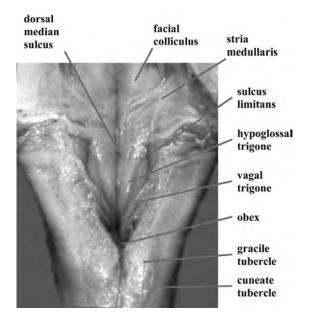

Figure 4.16 Rhomboid fossa.

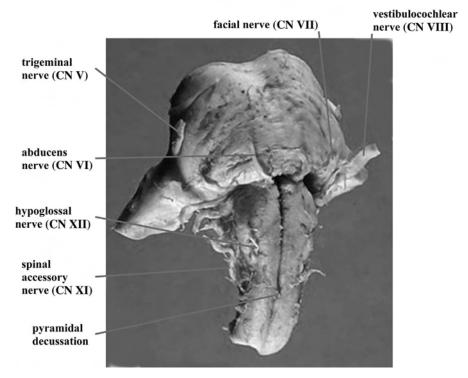

Figure 4.17*a* Brainstem with cranial nerves.

trigeminal nerve (CN V) exiting the middle cerebellar peduncle, the facial (CN VII), vestibulocochlear (CN VIII) nerves in the cerebellopontine angle, vagus (CN X), and glossopharyngeal (CN IX) nerves exiting the postolivary sulcus, and the hypoglossal nerves (CN XII) exiting the preolivary sulcus.

MIDSAGITTAL SECTION (MEDIAL ASPECT OF CEREBRAL HEMISPHERE)

The medial aspect of the brain is studied best on a midsagittal section. The frontal lobe extends caudally to the point where the central sulcus notches the midline where the **superior frontal gyrus** meets the **paracentral lobule** (Figs. 4.18,4.19). The rostral half of the paracentral lobule is a continuation of the primary motor cortex (precentral gyrus) and the caudal half is a continuation of the primary somatosensory cortex (postcentral gyrus). Both have a representation of the leg. The **limbic lobe** consists in part of frontal, parietal, and temporal lobes. The **subcallosal gyrus** lies under the genu of the corpus callosum and is contiguous with the **cingulate gyrus** above the corpus callosum, which extends inferiorly into the **parahippocampal gyrus**. The parietal lobe is separated from the occipital lobe by the **parietooccipital sulcus**. The medial aspect of the occipital lobe contains the **cuneus** and **lingual gyri**, the primary visual cortex, separated by the **calcarine fissure**.

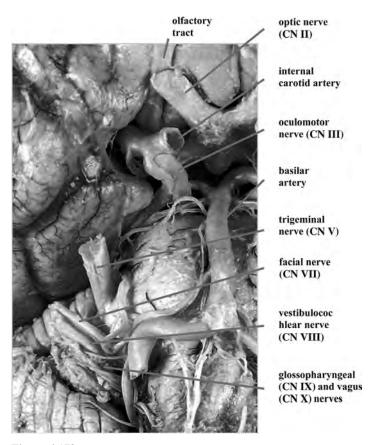

Figure 4.17b Cranial nerves with meninges and blood vessels intact.

The **corpus callosum** is a bridge between the two cerebral hemispheres, the largest commissure of the brain, interconnecting homologous cortical areas. It has a **genu**, **body**, and **splenium**. The **septum pellucidum** is a vertical membranous partition that extends from the corpus callosum to the **fornix**, separating the two **lateral ventricles** (the cavities within the hemispheres). The fornix is a large tract that carries efferents from the hippocampus.

The **interventricular foramen of Monro** connects each of the lateral ventricles to the midline **third ventricle** that separates the two thalami (Fig. 4.20). The **massa intermedia** or **interthalamic adhesion** is an adhesion of ependymal and glial cells across the third ventricle. The **pineal gland** and **habenula** belong to the epithalamus and are connected to the caudal superior aspect of the diencephalon. The **hypothalamus** is the ventralmost diencephalon that is delineated from the thalamus by the **hypothalamic sulcus**, a line in the wall of the third ventricle. The **anterior commissure** interconnects the temporal lobes. The **lamina terminalis** is a vertical membrane that runs from the anterior commissure to the **optic chiasm** and embryologically closed the rostral end of the developing neural tube, the anterior neuropore. The **pituitary stalk** or **infundibulum** connects the hypothalamus to the pituitary gland. The **mammillary bodies** are also part of the hypothalamus.

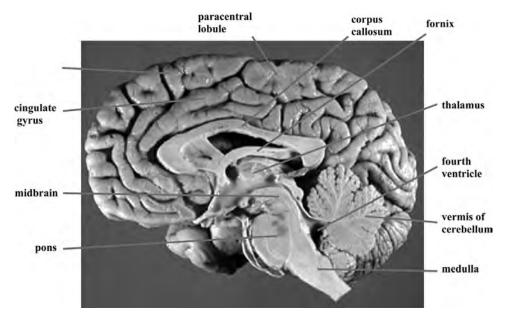

Figure 4.18 Midsagittal aspect of the cerebral hemisphere.

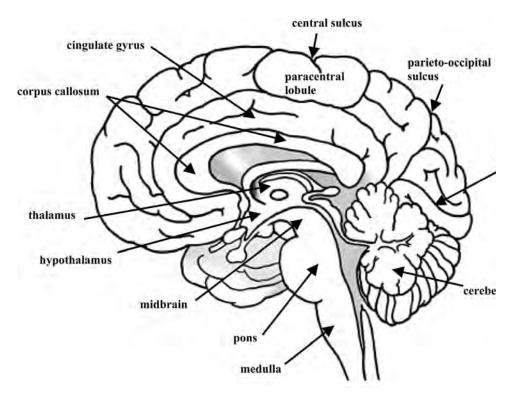

Figure 4.19 Midsagittal section of the brain.

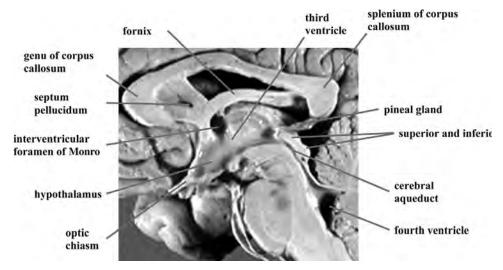

Figure 4.20 Midsagittal aspect of diencephalon, midbrain, and pons.

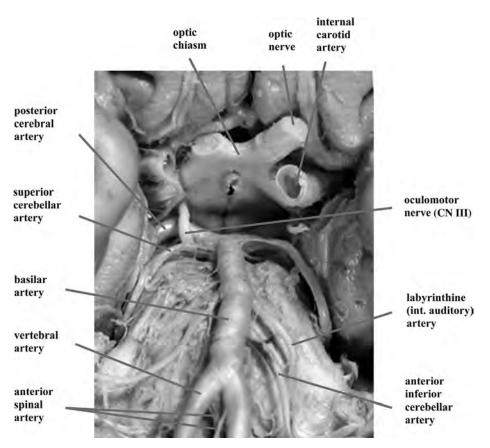

Figure 4.21 Circle of Willis and brainstem arteries.

The **cerebral aqueduct** of the midbrain connects the midline third ventricle to the fourth ventricle. The region above the cerebral aqueduct is referred to as the midbrain **tectum** and contains the corpora quadrigiemina (**superior** and **inferior colliculi**). The region below the aqueduct is the **midbrain tegmentum**.

The midline **vermis** of the cerebellum forms the roof of the fourth ventricle. The floor of the fourth ventricle is the **rhomboid fossa**, which overlies the pons and medulla. The pons is divided into the **pontine tegmentum** and **basilar pons**.

BLOOD SUPPLY OF THE BRAIN

The blood supply of the brain comes through two major arterial systems: the internal carotid system and vertebrobasilar system that anastamose on the base of the brain in the **cerebral arterial circle of Willis**. The **internal carotid artery** enters the skull through the internal carotid foramen, joins the circle of Willis, and gives rise to the anterior and middle cerebral arteries. The **vertebral arteries** enter the skull through the foramen magnum and join to form the **basilar artery**. Before joining, the vertebrals give rise to the paired **posterior spinal arteries** and unpaired **anterior spinal artery**, and the **posterior inferior cerebellar arteries**. The basilar artery gives off the **anterior inferior cerebellar arteries**, labyrhinthine (or internal auditory) **arteries**, **pontine arteries**, and **superior cerebellar arteries**, before bifurcating into its terminal branches, the **posterior cerebral arteries** (Figs. 4.21,4.22).

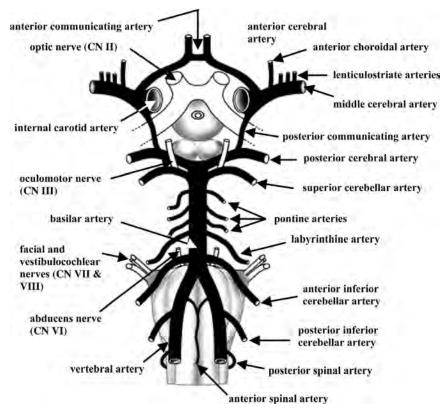

Figure 4.22 Circle of Willis and brainstem arteries.

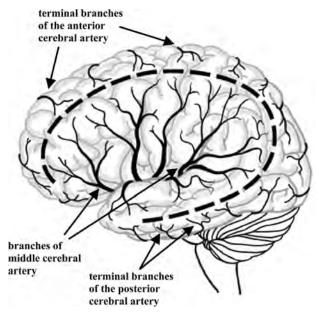

Figure 4.23*a* Middle cerebral arterial distribution.

The **anterior cerebral** arteries, which are derived from the internal carotid arteries, are connected through the **anterior communicating artery**. The branches of the anterior cerebral arteries supply the medial aspect of the frontal and parietal lobes through the parietooccipital sulcus (Figs. 4.23a,b). The **middle cerebral arteries** originate from the internal carotid artery and course laterally, giving off the small caliber **anterior choroidal arteries** and multiple **lenticulostriate arteries** that perforate the basal forebrain to supply the basal ganglia and internal capsule. The main trunk of the middle

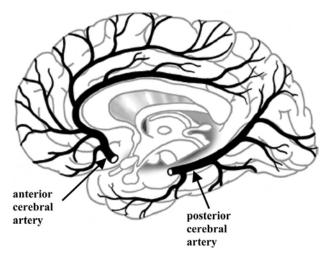

Figure 4.23b Middle cerebral arterial distribution.

cerebral artery emerges from the lateral sulcus and its branches supply the lateral aspect of the cerebral hemisphere. The **posterior cerebral arteries** are derived from the bifurcation of the basilar artery. After giving off branches to the basal midbrain, they supply the inferior aspect of the temporal lobe and medial aspect of the occipital lobe.

Sectional Anatomy of the Brain

CORONAL SECTION: HEAD OF CAUDATE NUCLEUS

In a coronal section through the rostral frontal lobe the **superior**, **middle**, and **inferior frontal gyri** are separated by the **superior** and **inferior frontal sulci** (Fig. 5.1). The **orbi-tofrontal gyri** are on the inferior aspect of the section. The **head of the caudate nucleus** is located in the lateral wall of the **anterior horn of the lateral ventricle**. The **genu of the corpus callosum** contains commissural fibers interconnecting homolgous areas of the frontal cortex. The **septum pellucidum** separates the lateral ventricles.

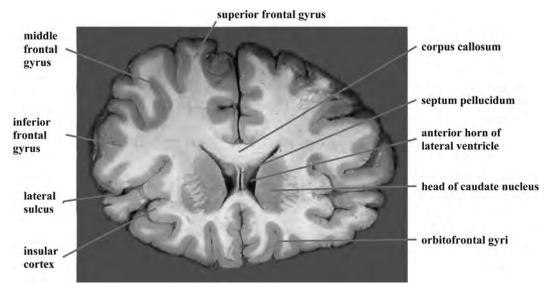

Figure 5.1 Coronal section through frontal lobe, head of caudate nucleus.

CORONAL SECTION: STRIATUM

The **anterior limb of the internal capsule** separates the head of the caudate nucleus from the putamen, known collectively as the **striatum** (Fig. 5.2). The **cingulate gyrus** (part of the limbic lobe) lies above the corpus callosum.

Digital Neuroanatomy, by George R. Leichnetz Copyright © 2006 John Wiley & Sons, Inc.

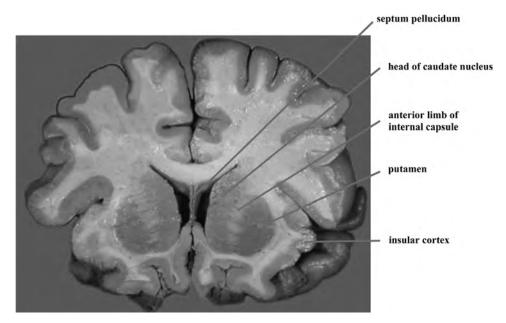

Figure 5.2 Coronal section through frontal lobe, showing striatum.

CORONAL SECTION: ANTERIOR COMMISSURE

The **anterior commissure** interconnects homologous areas of the lower portions of the temporal lobe. Although visualized best in horizontal section, a coronal section at the level of the anterior commissure passes through the **genu of the internal capsule**. The **putamen** is delineated from the **globus pallidus** by a lamina, and the two structures are known collectively as the **lentiform nucleus** (Fig. 5.3). The **external** capsule separates

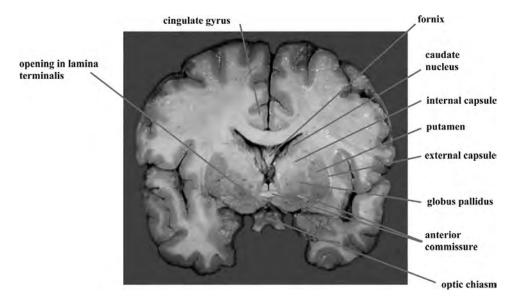

Figure 5.3 Coronal section at level of anterior commissure.

the lentiform nucleus from the claustrum, and the **extreme capsule** separates the claustrum from the **insular** cortex. The **lamina terminalis** extends from the anterior commissure to the **optic chiasm** and is a membrane that closes the rostral end of the third ventricle (which was the anterior neuropore of the embryonic neural tube).

CORONAL SECTION: OPTIC CHIASM, OPTIC TRACTS, AMYGDALA

The **thalamus** occupies the walls of the dorsal part of the **third ventricle** (Fig. 5.4). The **septum pellucidum** is a vertical partition between the lateral ventricles that runs from the **corpus callosum** to the **fornix**. At this level, the **interventricular foramen of Monro** connects the lateral ventricle to the third ventricle. The **posterior limb of the internal capsule** separates the thalamus from the lentiform nucleus. The **hypothalamus** occupies the walls of the ventral part of the third ventricle. The **optic tracts** are displaced laterally toward their ultimate termination in the lateral geniculate nucleus in the posterior thalamus. In the temporal lobe the **amygdala** lies deep to the rostral portion of the **parahippcampal gyrus**.

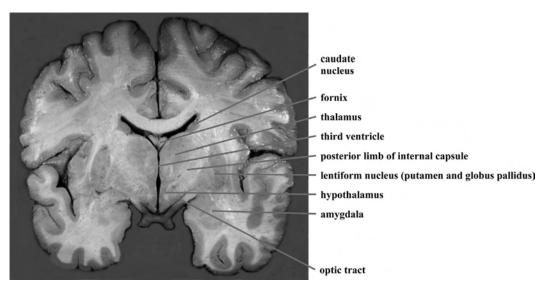

Figure 5.4 Coronal section through thalamus showing optic tracts and amygdala.

CORONAL SECTION: THALAMUS AND SUBTHALAMUS

A coronal section more caudally shows the **third ventricle** separating the divisions of the diencephalon. The **subthalamus** lies ventral to the thalamus and lateral to the hypothalamus (**mammillary bodies**) (Fig. 5.5). The **posterior limb of the internal capsule** separates the thalamus from the lentiform nucleus. In the temporal lobe the **hippocampal formation** (hippocampus + dentate gyrus) lies deep to the parahippocampal gyrus, ventromedial to the **temporal horn** (inferior horn) **of the lateral ventricle**.

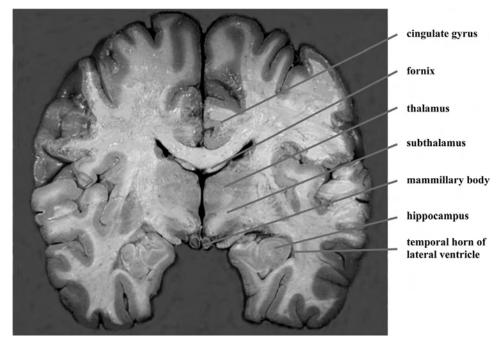

Figure 5.5 Coronal section through middlencephalon showing thalamus, hypothalamus, and subthalamus.

CORONAL SECTION: PULVINAR AND ROSTRAL MIDBRAIN

A coronal section through the caudal thalamus shows the **pulvinar** and **lateral** and **medial** geniculate bodies (Fig. 5.6). The pineal gland (part of the epithalamus) lies above the posterior commissure. The hippocampus is present in the temporal lobe ventromedial

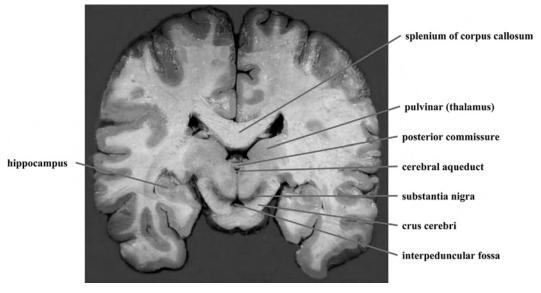

Figure 5.6 Coronal section through caudal diencephalon and rostral midbrain.

to the **temporal horn of the lateral ventricle**. The section traverses the rostral midbrain where the third ventricle is contiguous with the **cerebral aqueduct**. The midbrain tegmentum contains the **red nucleus** and **substantia nigra**. The posterior limb of the internal capsule continued into the **crus cerebri** of the midbrain.

CORONAL SECTION: HIPPOCAMPUS AND ORIGIN OF FORNIX

In a coronal section caudal to the thalamus, the **fornix** can be seen originating from the **hippocampal formation** (Fig. 5.7). The fimbria of the hippocampus becomes the crus of the fornix, and the body of the fornix courses rostrally over the thalamus. The two crura of the fornix are interconnected by the **hippocampal commissure**. On the caudal end of the thalamus the **pulvinar** protrudes above two elevations, the **medial** and **lateral geniculate bodies**, which are relay nuclei in the auditory and visual systems, respectively. Typically, a section at this level also passes through the rostralmost midbrain containing the **superior colliculus, cerebral aqueduct, substantia nigra,** and **crus cerebri** (cerebral peduncle).

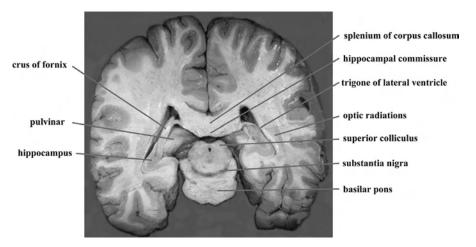

Figure 5.7 Coronal section through trigone showing origin of fornix from hippocampus and midbrain.

ROSTRAL MIDBRAIN

In a **rostral midbrain** section, the **tectum** lies above the level of the cerebral aqueduct and contains the **superior colliculus** (Fig. 5.8). The **cerebral aqueduct** connects the third ventricle of the diencephalon to the fourth ventricle. The **midbrain tegmentum** contains the **oculomotor nucleus, red nucleus,** and **substantia nigra.** Major descending tracts traverse the **crus cerebri**.

CAUDAL MIDBRAIN

In a **caudal midbrain** section, the **inferior colliculus** is in the tectum above the cerebral aqueduct. The core of the midbrain tegmentum at this level contains the **decussation of the superior cerebellar peduncle** where cerebellar efferents cross (Fig. 5.9). Typically, a portion of the **basilar pons** is present in the ventral portion of the bottom of the section.

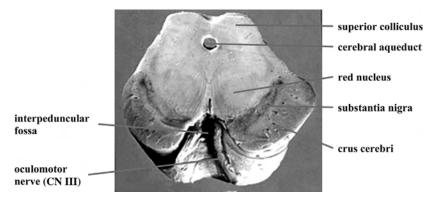

Figure 5.8 Rostral midbrain cross section.

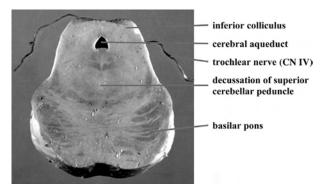

Figure 5.9 Caudal midbrain cross section with portion of basilar pons.

ROSTRAL PONS

In the **rostral pons**, the two **superior cerebellar peduncles** are connected by the **anterior medullary velum**, which forms a roof over the rostralmost **fourth ventricle** (Fig. 5.10). The pigmented **locus ceruleus** (principal source of norepinephrine in the brain) is seen in the periventricular gray matter. The **pontine tegmentum** is delineated from the **basilar pons** by the flat horizontal sensory tracts, the medial lemnisci. The striated crossing fibers are pontocerebellar fibers that originate from clusters of neurons in the basilar pons (basilar pontine nuclei) and enter the cerebellum through the middle cerebellar peduncle.

CAUDAL PONS

In a section through the **caudal pons** the **fourth ventricle** is near its widest point. Its floor on the dorsal aspect of the **pontine tegmentum** shows the **facial colliculus**, an elevation (medial to the sulcus limitans) produced by the facial nerve coursing over the abducens nucleus. The large **middle cerebellar peduncles** connect the basilar pons to the posterior lobe of the cerebellum (Fig. 5.11). Typically the **trigeminal nerve** (CN V)

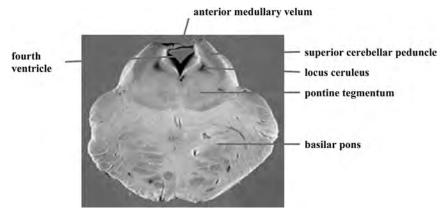

Figure 5.10 Rostral pons cross section.

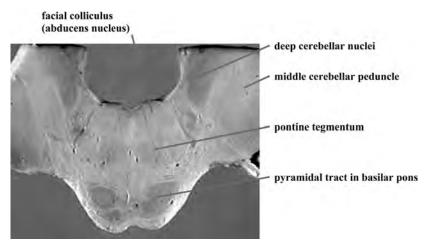

Figure 5.11 Caudal pons cross section.

comes off the peduncle. The large **pyramidal tracts** traverse the **basilar pons** en route to the pyramids of the medulla.

ROSTRAL MEDULLA AND DEEP CEREBELLAR NUCLEI

In the **rostral medulla** the fourth ventricle is at its widest and extends through the **lateral recesses** through the **foramen of Luschka** into the cisterna magna (the largest cistern of the subarachnoid space). These openings along with the midline **foramen of Magendie** are the only passages for CSF to move out of the ventricular system into the subarachnoid space (Figs. 5.12a,b). The **vestibulocochlear nerve (CN VIII)** courses over the dorsal aspect of the **inferior cerebellar peduncle** and ends in an elevation over the cochlear nucleus. The inferior cerebellar peduncle carries tracts from the medulla into the cerebellum. The **inferior olivary nucleus** lies deep to its surface landmark, the **olive**. The **glossopharyngeal (CN IX) and vagus (CN X) nerves** exit from the postolivary sulcus. The

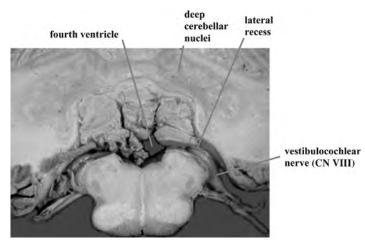

Figure 5.12*a* Rostral medulla cross section at level of lateral recesses, showing deep cerebellar nuclei.

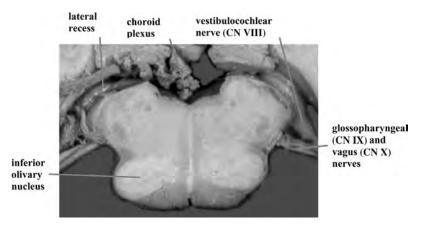

Figure 5.12b Rostral medulla cross section.

pyramidal (voluntary motor) **tracts** run deep to their surface landmarks, the **medullary pyramids**.

The cerebellum occupies the roof over the fourth ventricle. It has a midline portion, the **vermis**, and lateral **hemispheres**. Buried within the subcortical white matter, the **deep cerebellar nuclei** (fastigial, globose, emboliform, dentate) are the origin of cerebellar efferents that form the superior cerebellar peduncle.

CAUDAL MEDULLA

In the **caudal medulla** the fourth ventricle has narrowed down to the **obex** (Fig. 5.13). A triad of sensory nuclei occupy the dorsal and dorsolateral medulla: the **nucleus gracilis** (under the **gracile tubercle**), the **nucleus cuneatus** (under the **cuneate tubercle**), and the **spinal tract** and **nucleus of the trigeminal nerve** (under the **tuberculum cinereum**).

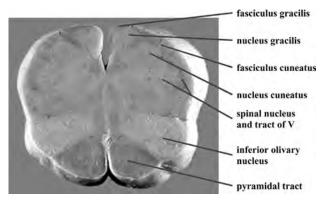

Figure 5.13 Caudal medulla cross section.

The inferior olivary nucleus and pyramidal tracts are seen in the ventral portion of the medulla within the medullary pyramid.

HORIZONTAL SECTION: LIMBS OF INTERNAL CAPSULE

Among the most important horizontal sections of the brain is one where the plane passes through the **internal capsule** showing its three subdivisions: the **anterior limb**, **genu**, and **posterior limb** (Fig. 5.14a,b). The anterior limb separates the **head of the caudate nucleus** from the **putamen**. The posterior limb separates the **thalamus** from the lentiform nucleus (**putamen + globus pallidus**). The **genu of the corpus callosum** innerconnects

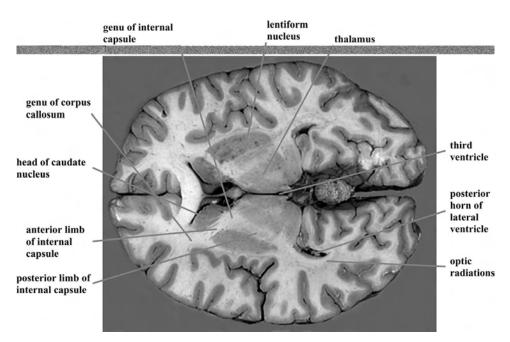

Figure 5.14a Horizontal section through internal capsule.

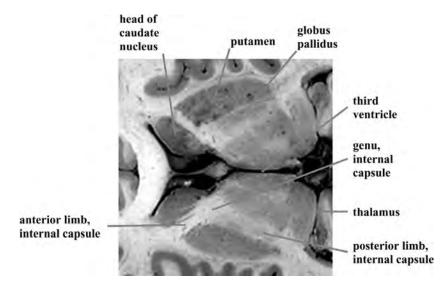

Figure 5.14b Basal ganglia and internal capsule.

the frontal lobes, and the **splenium of the corpus callosum** interconnects the occipital lobes. The **lateral ventricles** on either side of the septum pellucidum connect to the **third ventricle** (between the thalami) through the **interventricular foramen of Monro**. The **optic radiations** carrying fibers from the lateral geniculate nucleus to the **cuneus** and **lingual gyri** on the medial aspect of the occipital lobe course in the lateral wall of the **posterior horn** (occipital horn) **of the lateral ventricle**.

Introduction to Brain Imaging/MRIs

Magnetic resonance images (MRIs) are of such a quality that they superbly picture the sectional anatomy of the brain studied in the previous chapter. The manipulation of the physical properties of the apparatus allows the clinician to better visualize and delineate the borders of lesions or tumors. The T1 MRI has the customary gray/white appearance of the brain, whereas the T2 MRI provides a negative image. In this program MRIs in the coronal plane are emphasized, along with a small number of horizontal MRIs to illustrate the limbs of the internal capsule and cross sections of the brainstem.

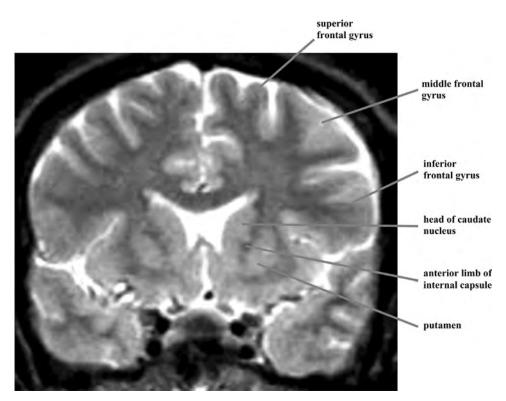

Figure 6.1 T2 MRI coronal plane through frontal lobe, striatum.

Digital Neuroanatomy, by George R. Leichnetz Copyright © 2006 John Wiley & Sons, Inc.

T2 CORONAL MRI: STRIATUM

In a coronal MRI through the frontal lobe, the **superior**, **middle**, and **inferior** frontal gyri are seen. The **cingulate gyrus** lies above the **corpus** callosum. The **head of the caudate nucleus** is separated from the **putamen** by the **anterior limb of the internal capsule**. The **anterior horns of the lateral ventricles** are separated by the **septum pellucidum** (Fig. 6.1).

T2 CORONAL MRI: ANTERIOR COMMISSURE

In a coronal MRI at the level of the **anterior commissure**, the **caudate nucleus** in the lateral wall of the lateral ventricle is separated by the **internal capsule** from the **putamen** and **globus pallidus** (lentiform nucleus). The **optic chiasm** lies below a small portion of the **third ventricle** (Fig. 6.2).

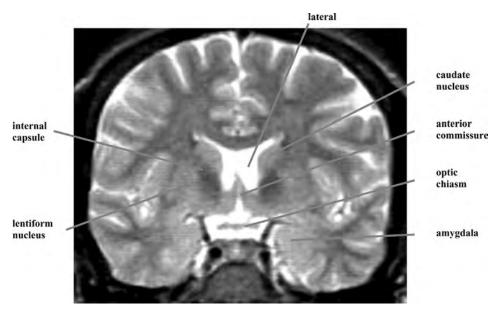

Figure 6.2 T2 MRI coronal plane through anterior commissure, optic chiasm.

T2 CORONAL MRI: LENTIFORM NUCLEUS AND AMYGDALA

In a coronal MRI through the rostralmost diencephalon a small portion of the **thalamus** and **hypothalamus** occupy the walls of the **third ventricle** (Fig. 6.3). The **body of the caudate nucleus** is separated from the **putamen** and **globus pallidus** (lentiform nucleus) by the **posterior limb of the internal capsule**. In the temporal lobe, the **amyg-dala** is medial to the **temporal horn of the lateral ventricle**.

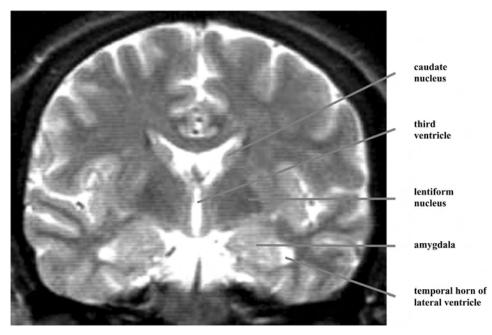

Figure 6.3 T2 MRI coronal plane through lentiform nucleus, amygdala.

T2 CORONAL MRI: THALAMUS, MIDBRAIN, AND PONS

In a coronal MRI through the middiencephalon, the two **thalami** occupy the walls of the **third ventricle** (Fig. 6.4). The lateral ventricles are connected to the third ventricle through the **intervertebral foramina of Monro**. The **posterior limb of the internal capsule** is contiguous with the **crus cerebri of the midbrain** into the **basilar pons**.

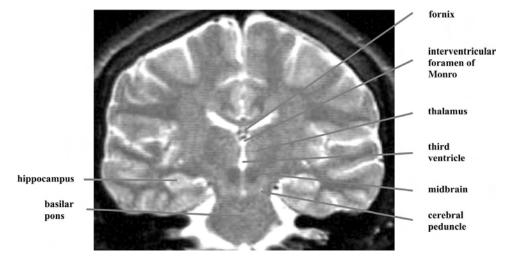

Figure 6.4 T2 MRI coronal plane through thalamus, midbrain, and pons.

The **red nucleus** is present in the midbrain tegmentum. The **hippocampus** is present within the **parahippocampal gyrus** medial to the temporal horn of the lateral ventricle.

T2 CORONAL MRI: PULVINAR AND BRAINSTEM (MIDBRAIN, PONS, MEDULLA)

A coronal MRI through the caudal portion of the thalamus shows the **pulvinar** (Fig. 6.5). The **hippocampal formation** in the ventromedial temporal lobe is deep to the parahippocampal gyrus and medial to the temporal horn of the lateral ventricle. The **fornix**, which is the principal efferent tract of the hippocampus, originates from the hippocampus.

In this plane of section the brainstem is cut in longitudinal section such that portions of all three subdivisions are seen: **midbrain**, **pons**, and **medulla**. The **superior** and **inferior colliculi** on the dorsal aspect of the midbrain lie on either side of the **cerebral aqueduct**. The **middle cerebellar peduncles** are large bundles of fibers that connect the **basilar pons** to the cerebellum. The **medulla** is contiguous with the **cervical spinal cord** through the foramen magnum.

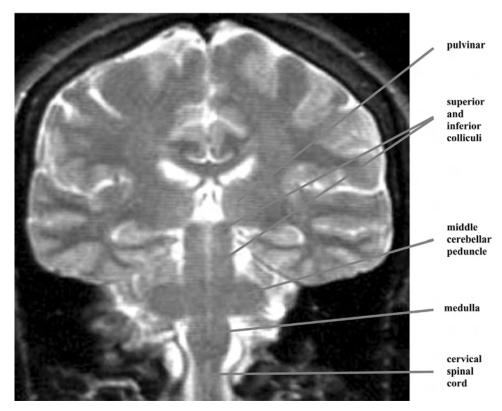

Figure 6.5 T2 MRI coronal plane through pulvinar and brainstem.

T2 MIDSAGITTAL MRI AND DIENCEPHALIC GLIOMA

A midsagittal MRI shows the **superior frontal gyrus** extending into the **paracentral lobule** that surrounds the central sulcus where it notches the dorsal midline. The **cingulate gyrus** lies above the **genu**, **body**, and **splenium of the corpus callosum** (Fig. 6.6a). The **thalamus** and **hypothalamus** of the diencephalon occupy the walls of the **third ventricle**. The **pituitary gland** rests in the sella turcica in the body of the sphenoid bone. The **midbrain tegmentum** lies anterior, whereas the **midbrain tectum** containing the **superior** and **inferior colliculi** lie posterior, to the **cerebral aqueduct**. The **basilar pons** and **pontine tegmentum** and **medulla** lie posterior to the **fourth ventricle**.

The **brainstem** and **cerebellum** occupy the **posterior cranial fossa** (infratentorial compartment below the **tentorium cerebelli**).

The adjacent midsagittal T2 MRI reveals two **gliomas** that involve the thalamus and hypothalamus but appear to spare the midbrain.

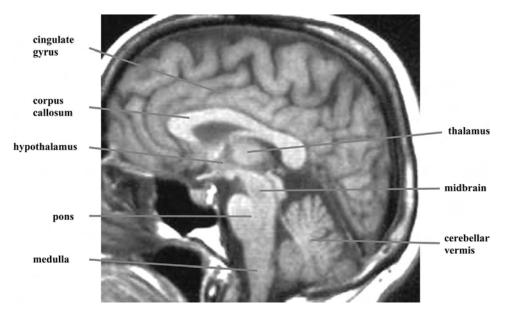

Figure 6.6*a* MRI midsagittal.

T2 HORIZONTAL MRI: INTERNAL CAPSULE AND CVA IN BASAL GANGLIA

An MRI in the horizontal plane through the internal capsule reveals its three subdivisions: **anterior limb**, **genu**, and **posterior limb of the internal capsule** (Fig. 6.7a). The anterior limb separates the **head of the caudate nucleus** from the **putamen**. The posterior limb separates the **thalamus** from the lentiform nucleus (**putamen** + **globus pallidus**). The **genu of the corpus callosum** innerconnects the frontal lobes, and the **splenium of the corpus callosum** interconnects the occipital lobes. The

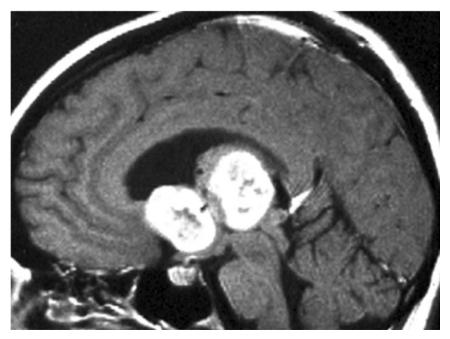

Figure 6.6b MRI midsagittal with diencephalic gliomas.

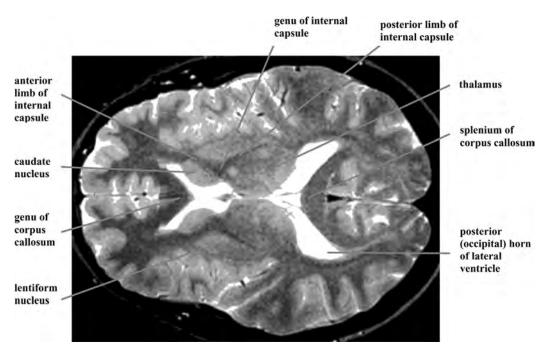

Figure 6.7*a* T2 MRI horizontal plane through internal capsule.

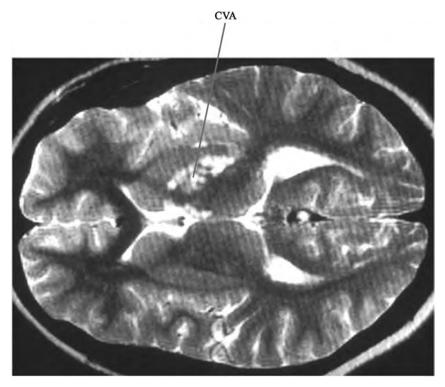

Figure 6.7b T2 MRI horizontal through internal capsule with CVA in basal ganglia.

lateral ventricles on either side of the septum pellucidum connect to the third ventricle (between the thalami) through the interventricular foramen of Monro. The optic radiations carrying fibers from the lateral geniculate nucleus to the cuneus and lingual gyri on the medial aspect of the occipital lobe, course in the lateral wall of the posterior horn (occipital horn) of the lateral ventricle.

The adjacent horizontal T2 MRI reveals a **cerebrovascular accident** (CVA) involving the internal capsule and lentiform nucleus (putamen and globus pallidus). The thalamus appears to be spared (Fig. 6.7b).

T2 HORIZONTAL MRI: MIDBRAIN AND GLIOBLASTOMA IN MIDBRAIN TEGMENTUM

An MRI in a horizontal plane through the inferior aspect of the frontal and temporal lobes (see **parahippocampal gyri**) traverses the rostral midbrain and a small portion of the anterior lobe of the cerebellum. The **rostral midbrain** at this level shows the **superior colliculi** and **cerebral aqueduct**, **red nuclei**, and **cerebral peduncles** (crura cerebri) separated by the **interpeduncular fossa** (Fig. 6.8a). The ventralmost **hypothalamus** containing the **mammillary bodies** surround a small portion of the **third ventricle** (infundibular recess). The adjacent **optic tracts** are also seen. The proximal portions of the **middle cerebral arteries** are visualized by contrast media.

The adjacent horizontal T2 MRI reveals a **glioblastoma** in the midbrain tegmentum (Fig. 6.8b).

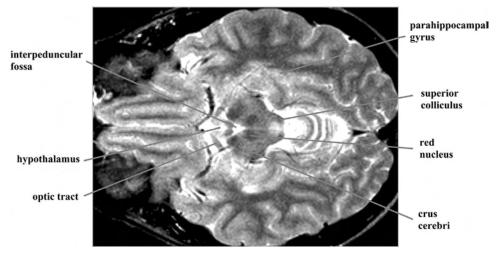

Figure 6.8a T2 MRI horizontal through midbrain.

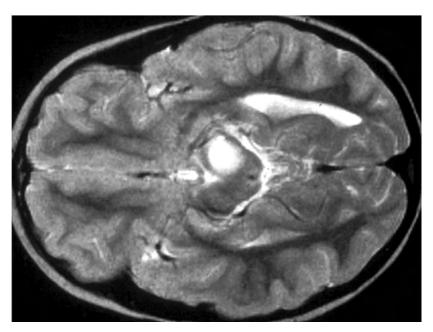

Figure 6.8b T2 MRI horizontal showing glioblastoma in midbrain.

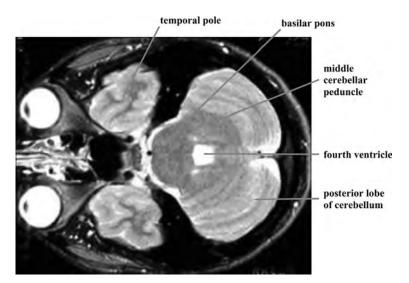

Figure 6.9 T2 MRI horizontal through temporal poles and pons.

T2 HORIZONTAL MRI: PONS AND CEREBELLUM

A horizontal MRI at a low plane that passes through the eyes shows the **temporal poles** and the level of the **pons** (Fig. 6.9). The **cerebellar posterior lobe** lies posterior, and the **pontine tegmentum** and **basilar pons** lie anterior, to the fourth ventricle. The **superior cerebellar peduncles** form the walls of the fourth ventricle, and the **middle cerebellar peduncles** connect the basilar pons to the cerebellum. The **basilar artery** contains contrast media.

abducens nerves (CN VI), 35, 52 amygdala, 69, 69f, 78 T2 MRI, 79f angular gyrus, 49 anterior cerebral arteries, 64 anterior choroidal arteries, 64 anterior clinoid processes, 34 anterior commissure, 68, 68f anterior communicating artery, 64 anterior cranial fossae, 33-35, 34f anterior horn motor neurons, 7f anterior horn of lateral ventricles, 67, 78 anterior limb of internal capsule, 67, 75, 78, 81 anterior medullary velum, 56, 72 anterior spinal artery, 42, 63 arachnoid granulations, 39 arachnoid membrane, 39 cerebral hemisphere, 38f arachnoid trabeculae, 39 arachnoid villi, 39f arteries, 63 astrocytes, 1, 13 asymmetric synapse, 25 axodendritic synapses, 22 axon, 10 axon hillock. 10 axon terminals, 25

basal ganglia, 55f, 57f, 76f T2 horizontal MRI, 81-82, 83f basilar artery, 63, 85 basilar pons, 52, 63, 71, 72, 73, 79, 80, 81, 85 bipolar neurons, 1, 3, 3f, 4f, 5f cochlear ganglion, 5f vestibular ganglion, 5f blood-brain barrier, 13 boutons, 25 brain, 1, 61f blood supply, 63-65 gross anatomy, 47-65 sectional anatomy, 67-76 brain imaging, 77-85 brainstem, 54, 55f, 56f, 58f, 59f, 81 T2 coronal MRI, 80, 80f

brainstem arteries, 63f Broca's motor speech area, 49

calcarine fissure, 59 capsules, 13 cauda equina, 40 caudal diencephalon, 70f caudal medulla, 74-75, 75f caudal midbrain, 71, 72f caudal pons, 72-73, 73f caudate nucleus, 78 body, 78 head, 67, 75, 78, 81 cell body, 21-31, 23f central nervous system (CNS), 1 multipolar neurons, 6 neuroglia, 13 central sulcus, 47 cerebellar peduncles, 53-54, 54f cerebellar posterior lobe, 85 cerebellar vermis, 53, 54f cerebellopontine angle, 52 cerebellum, 53-54, 53f, 81 anterior lobe, 53 primary fissure, 53 T2 horizontal MRI, 85 cerebral aqueduct, 63, 71, 80, 81, 83 cerebral arterial circle of Willis, 63 cerebral cortex, 14f cerebral hemisphere, 47f, 61f arachnoid membrane, 38f medial aspect, 59-63 cerebral lobes, 48f cerebral peduncles, 51, 83 cerebral veins, 37 cerebrovascular accident (CVA), 83 T2 horizontal MRI, 81-82 cerebrum lobes, 47-48 cervical enlargements, 39 cervical spinal cord, 41-43, 42f, 80 cingulate gyrus, 59, 67, 78, 81 circle of Willis, 62f, 63f clinoid processes, 35 CN I, 34

CN II, 34, 51, 57 CN III, 35, 51, 57 CN IV, 35, 51, 55 CN V, 52, 59, 72-73 maxillary and mandibular division, 35 nucleus, 74 CN VI. 35. 52 CN VII, 35, 52, 59 CN VIII, 35, 52, 59, 73 CN IX, 35, 52, 59, 73 CN X, 35, 52, 59, 73 CN XI. 35 CN XII, 35, 52, 59 CNS. See central nervous system (CNS) coccygeal ligament, 39 cochlear ganglion bipolar neurons, 4 collateral sulcus, 51 columns, 13 cones, 3, 4f conus medullaris, 39 coronal section, 67 corpora quadrigemina, 55 corpus callosum, 60, 69, 78 body, 60 genu, 67, 75, 81 splenium, 76 cortex, 12 cranial sensory ganglia, 3 cribriform plate of ethmoid bone, 34 crus cerebri. 71 midbrain, 79 cuneate tubercle, 57, 74 cuneatus, 42 cuneus, 76 cuneus gyri, 59, 83 CVA. See cerebrovascular accident (CVA) cytoarchitecture, 11f

deep cerebellar nuclei, 73–74, 74 dendrites, 10, 22 dendritic spines, 22–27 dense core vesicles, 26–27 denticulate ligament, 39 diaphragma sella, 36 diencephalic glioma MRI, 82f T2 midsagittal MRI, 81 diencephalon, 51, 52f, 55, 62f dorsal funiculi, 41, 42 dorsal horn, 42 dorsal intermediate sulcus, 42 dorsal median septum, 42 dorsal median sulcus, 41, 56 dorsal root ganglia, 3 dorsal roots, 42 dorsolateral sulcus, 42 dural sac, 39 dura mater, 35–39, 36f dura reflections, 35–39 dura sinuses, 35–39

electron microscopy (EM) neurohistology, 21-31 EM. See electron microscopy (EM) EM axodendritic synapse, 26f EM axon terminals, 26f, 27f EM dendrite, 24f, 25f emerging peripheral cells, 1 EM fibrous astrocytic process, 28f EM Golgi complex, 23f EM interfascicular oligodendrocytes, 29f EM neuronal cell body, 21f EM neuronal soma, 22f EM perineuronal oligodendrocytes, 29f EM protoplasmic astrocytes, 28f EM unmyelinated axons, 31f endoneurium, 18-19, 19f epidural space, 35 epineurium, 18-19 epipial layer, 39 excitatory synapses, 26 external capsule, 68

facial colliculi, 56, 72 facial nerves (CN VII), 35, 52, 59 falx cerebri, 35, 37f fasciculi, 12 fasciculus cuneatus, 57 fasciculus gracilis, 42, 57 fibroblast nuclei, 19, 19f fibrous astrocytes, 13–17, 15f, 27 filum terminale, 39 flattened vesicles, 26 flocculonodular lobe cerebellum, 53 flocculus, 52 foramen magnum, 35 foramen of Luschka, 73 foramen of Magendie, 73 foramen ovale, 35 foramen rotundum, 35 fornix, 60, 69, 80 fourth ventricle, 56, 72, 81 stria medullaris, 56 frontal lobe, 48f, 49, 67f inferior aspect, 51 MRI, 77f front lobe, 47, 51f, 68f funiculi, 13

genu, 60 corpus callosum, 67, 75, 81 internal capsule, 68, 75, 81 glial filaments, 27 glioblastoma, 83 T2 horizontal MRI, 83 gliomas, 81 globus pallidus, 68, 75, 78 glossopharyngeal nerves (CN IX), 35, 52, 59, 73 Golgi complex, 10, 21–31 gracile tubercle, 57, 74 gray matter *vs.* white matter, 11–13 great cerebral vein of Galen, 37

habenula, 60 hemisphere, 53, 74 hippocampal commissure, 71 hippocampal formation, 69, 71, 80 hippocampus, 70, 71, 80 horizontal section, 75–76 hypoglossal foramina, 35 hypoglossal nerves (CN XII), 35, 52, 59 hypothalamic sulcus, 60 hypothalamus, 60, 69, 78, 81, 83

inferior cerebellar peduncle, 54, 73 inferior colliculi, 55, 63, 71, 80, 81 inferior frontal gyrus, 49, 67, 78 inferior frontal sulci, 49 inferior olivary nucleus, 73 inferior parietal lobules, 49 inferior sagittal sinus, 37 inferior sulci, 67 inferior temporal gyrus, 51

inferior temporal sulcus, 51 infundibulum, 60 inhibitory vesicles, 26 insular lobe, 47, 49-50, 50f interfascicular oligodendrocytes, 27 intermediate zone, 42 internal auditory arteries, 63 internal auditory meatus, 35 internal capsule, 75, 75f, 78 genu, 68, 75, 81 posterior limb, 69, 75, 78, 79, 81 T2 horizontal MRI, 81-82, 82f internal carotid artery, 63 interpeduncular fossa, 51, 83 interthalamic adhesion, 60 interventricular foramen of Monro, 60, 69, 76, 79, 83 intimal layer, 39 intraparietal sulcus, 49 intraperiod lines, 31 ionotropic, 10

jugular foramen, 35

labyrinthine arteries, 63 laminae, 13 lamina terminalis, 60 lateral funiculi, 41 lateral geniculate bodies, 70 lateral horn, 43 lateral occipital gyri, 50 lateral recesses, 73 lateral sulcus, 47 lateral ventricles, 60, 76, 83 posterior horn, 76, 83 lenticulostriate arteries, 64 lentiform nucleus, 68 T2 MRI, 79f less wings of sphenoid bone, 34 light-microscopy (LM) neurohistology, 1-19 limbic lobe, 59 lingual gyri, 59, 76, 83 lipofuscin, 21-31 LM. see light-microscopy (LM) locus ceruleus, 72 lumbar cistern, 41 lumbar enlargements, 39 lumbar spinal cord, 44-45, 44f lumbosacral spinal cord, 44f lysosomes, 10, 21-31

magnetic resonance imaging (MRI), 77-85 midsagittal, 81f T2 coronal anterior commissure, 78 lentiform nucleus and amygdala, 78 striatum, 78 major dense lines, 27 mammillary bodies, 51, 60-61, 69 massa intermedia, 60 medial geniculate bodies, 70 medulla, 52, 52f, 56, 57, 80 T2 coronal MRI, 80 medullary pyramids, 52, 74 meninges, 33-45 mesencephalon, 55 metabotropic, 10 microglia, 1, 13-17 midbrain, 51, 52f, 54f, 55, 57f, 62f crus cerebri, 79 T2 horizontal MRI, 83, 84f T2 MRI, 79, 79f midbrain tectum, 81 midbrain tegmentum, 63, 71, 81 T2 horizontal MRI, 83 middiencephalon, 70f middle cerebellar peduncles, 52, 54, 72, 80, 85 middle cerebral arterial distribution, 64f middle cerebral arteries, 64, 83 middle cranial fossae, 33-35, 34f middle frontal gyrus, 49, 67, 78 midsagittal section, 59-63 mitochondria, 10, 21-31, 25 motor neurons spinal cord, 6f MRI. See magnetic resonance imaging (MRI) multipolar motor neurons spinal cord, 6f multipolar neurons, 1, 5-6, 10, 10f CNS. 6 multipolar Purkinje neurons, 8f cerebellar cortex, 9f multipolar pyramidal neurons, 8f cerebral cortex, 7f myelin, 27 myelinated axons, 12, 12f, 27-31, 30f myeloarchitecture, 11f

nerve plexuses, 1 nerves, 1, 57–59, 60f neurofilaments, 22 neuroglia, 1, 13–17 CNS, 13 neuronal soma, 21–31, 23f neuron cell body, 21 neurons, 1–9 neurotubules, 22 Nissl substance, 10 nodes of Ranvier, 10 nucleolus, 10, 21 nucleus, 10, 11, 21 Schwann cells, 19, 19f nucleus cuneatus, 74 nucleus gracilis, 74

obex, 56, 74 occipital lobe, 47, 50 occipitotemporal gyrus, 51 oculomotor nerves (CN III), 35, 51, 57 oculomotor nucleus, 71 olfactory bulb, 51 olfactory nerves (CN I), 34 olfactory tract, 51, 57 oligodendrocytes, 1, 13-17, 16f, 17 olive, 73 optic chiasm, 51, 57, 60, 69, 78, 78f optic foramina, 34 optic nerves (CN II), 34, 51, 57 optic radiations, 76, 83 optic tracts, 51, 69, 69f, 83 orbitofrontal gyri, 51, 67 organelles, 21-31 origin of fornix, 71

paracentral lobule, 59, 81 parahippocampal gyrus, 51, 59, 69, 80, 83 parietal lobe, 47, 49, 49f parietooccipital gyrus, 59 pars opercularis, 49 pars orbitalis, 49 pars triangularis, 49 perineurium, 18-19 perineuronal oligodendrocytes, 27 peripheral nerve, 18-19 cross section, 18f, 19f peripheral nervous system (PNS), 1 multipolar neurons, 5-6 perivascular end feet, 13 petrous portion of temporal bone, 35 pia mater, 39 pineal gland, 55, 60, 70 pituitary gland, 34, 81 pituitary stalk, 60 PNS. See peripheral nervous system (PNS) pons, 52, 52f, 56, 62f T2 coronal MRI, 80 T2 horizontal MRI, 85, 85f T2 MRI, 79, 79f pontine arteries, 63 pontine tegmentum, 63, 72, 85 pontomedullary junction, 52 postcentral gyrus, 49 posterior cerebellar arteries, 63 posterior cerebral arteries, 65 posterior commissure, 70 posterior cranial fossae, 33-35, 35f posterior inferior cerebellar arteries, 63 posterior lobe cerebellum, 53 posterior spinal arteries, 63 postsynaptic densities, 25 precentral gyrus, 49 prenodular fissure cerebellum, 53 preoccipital notch, 47 preolivary sulcus, 52 presynaptic densities, 25 protoplasmic astrocytes, 13-17, 13f, 14f, 17f, 18f, 27 pulvinar T2 coronal MRI, 80, 80f pulvinar geniculate bodies, 70, 71 pulvinar midbrain, 70-71 putamen, 68, 75, 78, 81 pyramidal decussation, 52 pyramidal tracts, 73, 74

red nucleus, 71, 80, 83 RER. *see* rough endoplasmic reticulum (RER) retina bipolar neurons, 3 rhomboid fossa, 56, 58f, 63 rods, 3, 4f rostral medulla, 73–74, 74f rostral midbrain, 70–71, 70f, 71, 72f, 83 rostral pons, 72, 73f rough endoplasmic reticulum (RER), 21–31, 21f round vesicles, 25

sacral spinal cord, 44–45, 45f Schwann cells, 27–31 nuclei, 19, 19f sella turcica, 34 septum pellucidum, 60, 67, 69, 78 skull, 33–45, 33f spinal accessory nerves (CN XI), 35 spinal cord, 1, 33-45, 40f gross anatomy, 39-41, 41f ventral horns, 12f spinal nerves, 1, 40 spinal tract, 74 splenium, 60 corpus callosum, 76, 81 straight sinus, 37 striatum, 67 subarachnoid space, 39 subcallosal gyrus, 59 subcortical white matter, 15f substantia nigra, 71 subthalamus, 69 sulcus limitans, 56 superior cerebellar arteries, 63 superior cerebellar peduncle, 54, 72, 85 decussation, 71 superior colliculi, 55, 63, 71, 80, 81, 83 superior frontal gyrus, 49, 59, 67, 78, 81 superior frontal sulci, 49 superior orbital fissure, 35 superior parietal lobules, 49 superior sagittal sinus, 36 superior sulci, 67 superior transverse temporal gyri, 49 supramarginal gyrus, 49 symmetric synapse, 25 synapse, 10 synaptic cleft, 10 synaptic vesicles, 10, 25

tectum, 71 temporal horn of lateral ventricle, 69, 71, 78 temporal lobe, 47, 49-50, 50f, 51f inferior aspect, 51 temporal poles, 85 T2 horizontal MRI, 85f tentorial notch, 36 tentorium cerebelli, 35, 37f, 38f thalamus, 54, 55, 55f, 56f, 57f, 69, 69f, 75, 78, 81 T2 MRI, 79, 79f third ventricle, 60, 69, 76, 78, 83 thoracic spinal cord, 43, 43f tracts, 12 translucent vesicles, 25, 26 transverse sinus, 37 trigeminal nerves (CN V), 52, 59, 72-73 maxillary and mandibular division, 35 nucleus, 74 trochlear nerves (CN IV), 35, 51, 55

tuber cinereum, 51 tuberculum cinereum, 74

uncus, 51 unipolar neurons, 1, 1f, 2f unmyelinated axons, 27–31 unmyelinated nerves, 31 unmyelinated PNS nerves, 17, 17f

vagus nerves (CN X), 35, 52, 59, 73 ventral funiculi, 41

ventral horn, 42–43 ventral median fissure, 42, 52 ventral roots, 42 ventrolateral sulcus, 42 vermis, 53, 63, 74 vertebral arteries, 63 vestibular ganglion, 5 vestibulocochlear nerves (CN VIII), 35, 52, 59, 73

white matter, 12 *vs.* gray matter, 11–13